## 2. ARTICULATIONES CARTILAGINEA (YARI OYNAR) EKLEMLER

\***Synchondrosis**-sternum ve kostalar arası eklemler

\***Symphysis**-Eklem yüzleri arasında fibrokartilaginöz bir discus bulunur



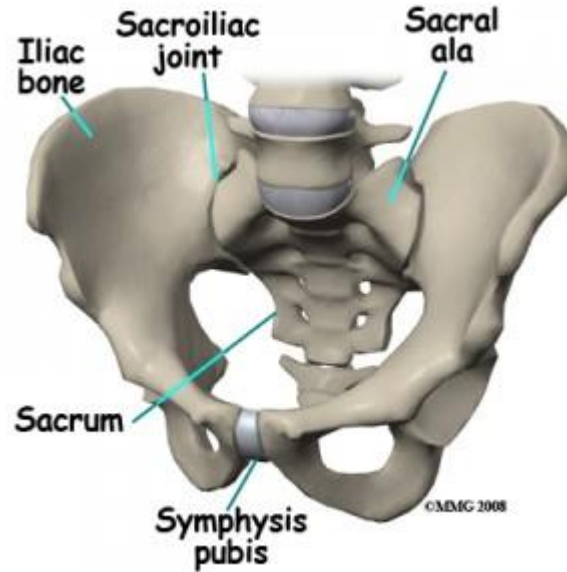

### 3. ARTICULATIONES SYNOVIALES (OYNAR) EKLEMLER

\*Capsula Articularis (Eklem Kapsülü)

\*Cavum Articulare (Eklem Boşluğu)

\*Synovia

\*Cartilago Articularis  
(Eklem Kıkırdığı)

\*Ligament

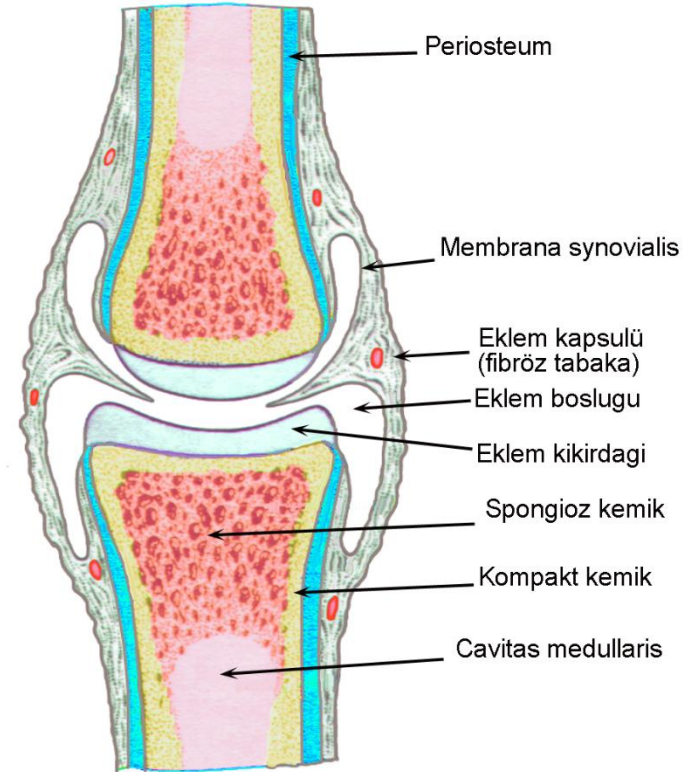

**Right knee in flexion: anterior view**

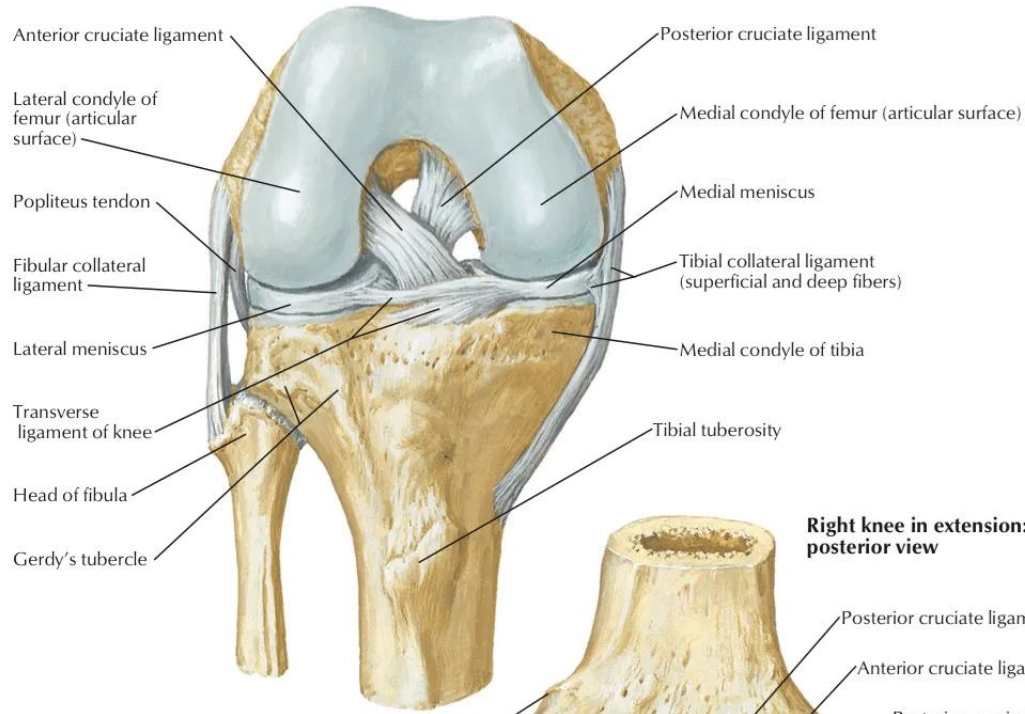

**Right knee in extension: posterior view**





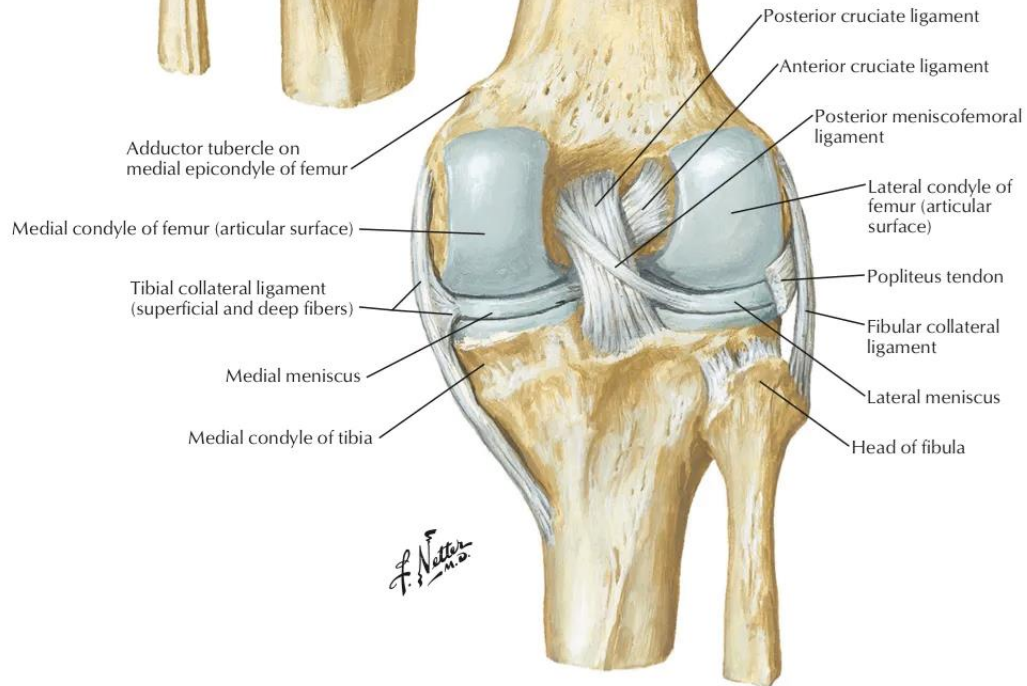

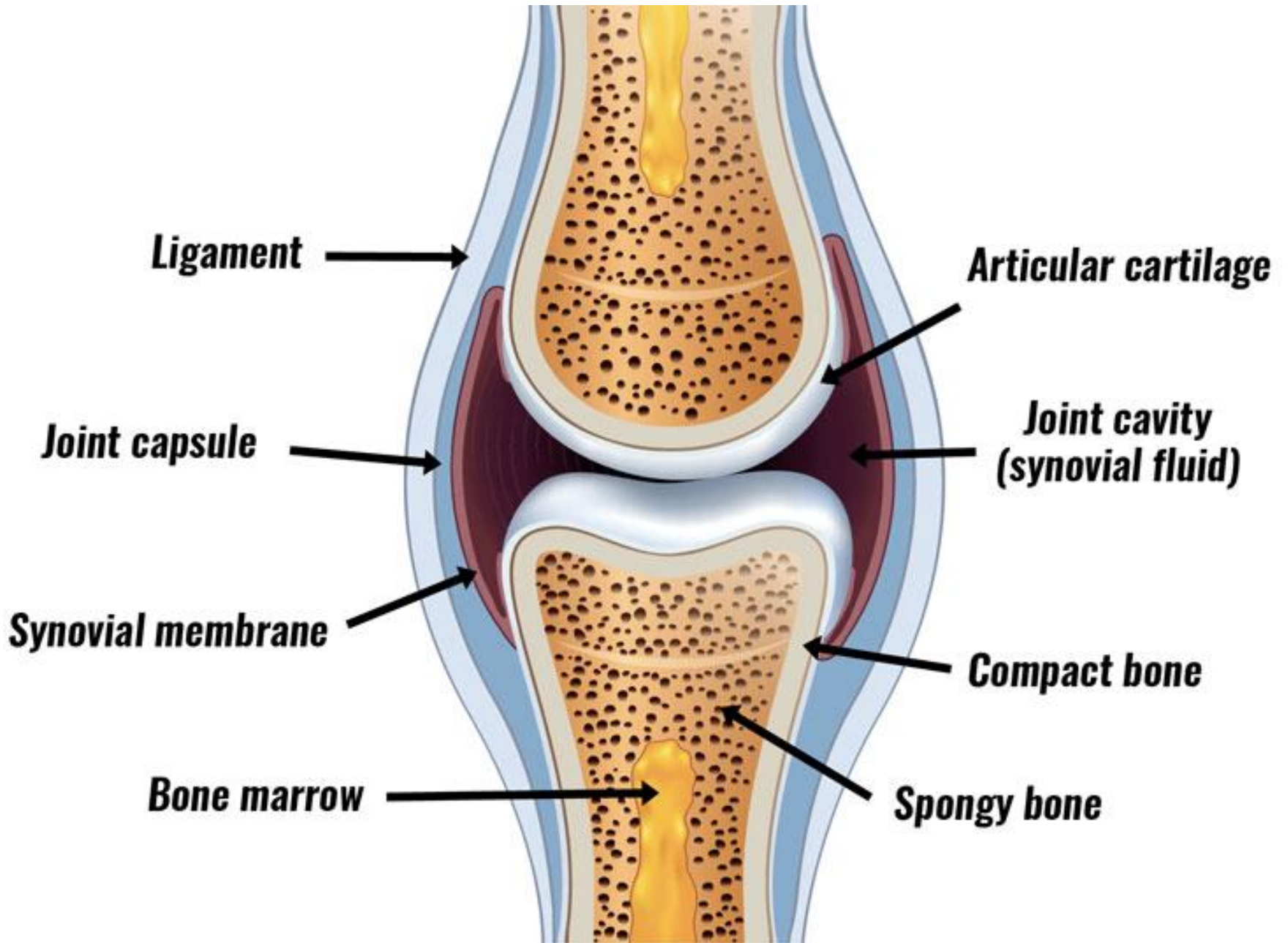

Articular Cartilage



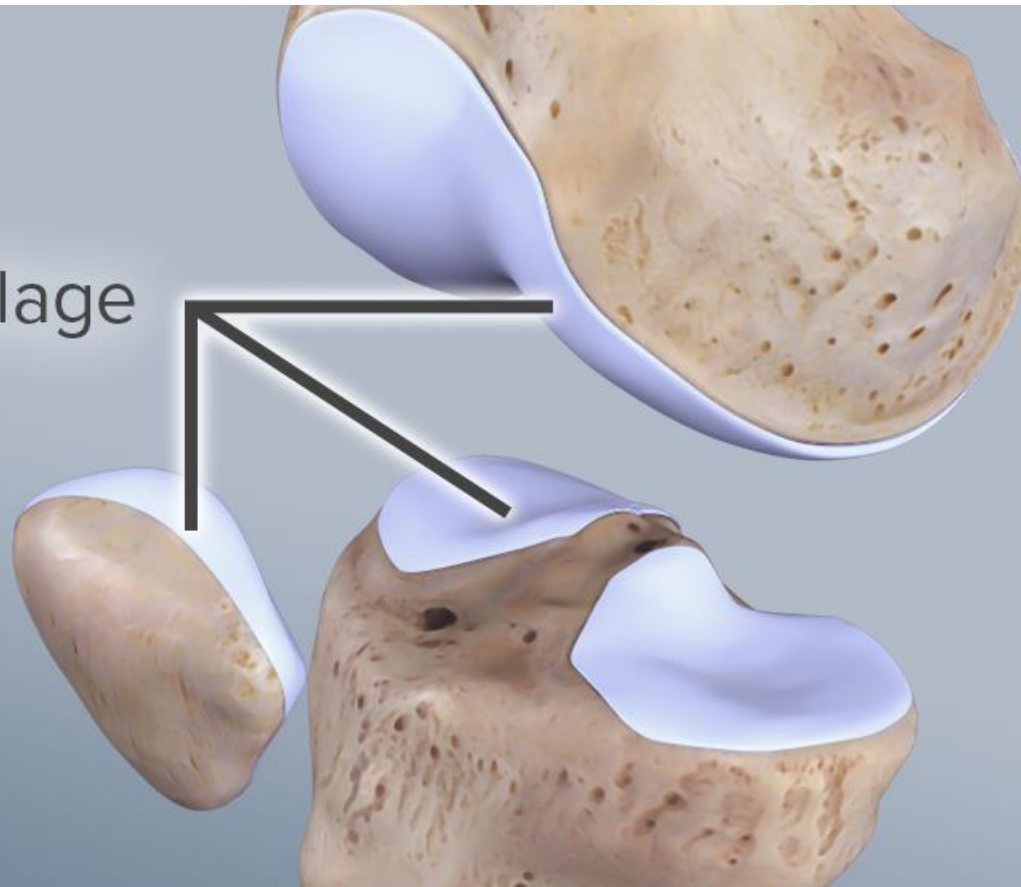

- Synovial sıvı
  - Kayma
  - Beslenme
  - Artık madde absorpsiyonu