Lab Practice Connective Tissue & Adipose Tissue

Assoc. Prof. Sinan Özkavukcu

Connective Tissue Specialized Embryonic **Connective Tissue** Connective Connective Tissue Proper Tissue Adipose Tissue Mesenchyme Cartilage Loose (areolar) Bone Mucous Blood Connective Tissue Lymph Dense connective tissue Hematopoietic •Irregular (bone marrow) Regular

Embryonic Connective Tissue

Mesenchyme

Mucous
Connective
Tissue

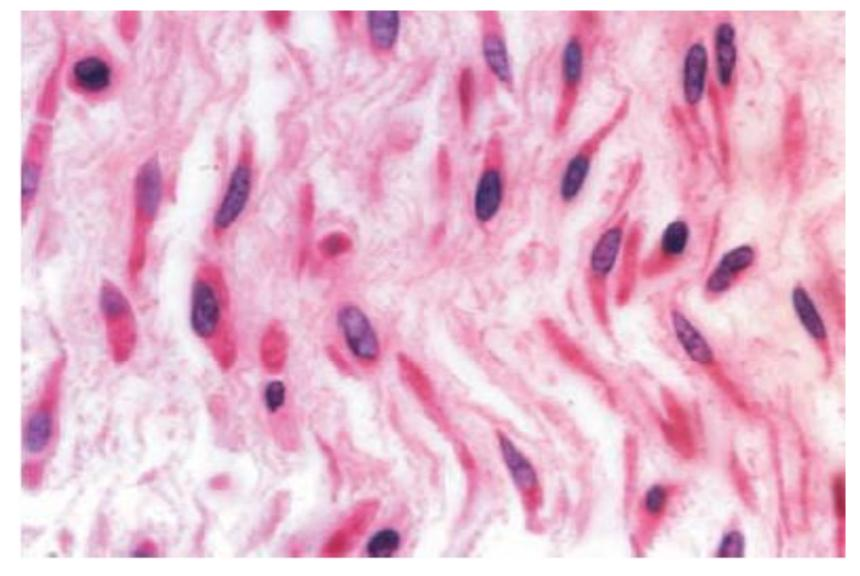

Mesenchymal cells Euchromatic Small, spindle-shaped Gap junctions

Extracellular matrix Viscous ground substance Reticular fibers

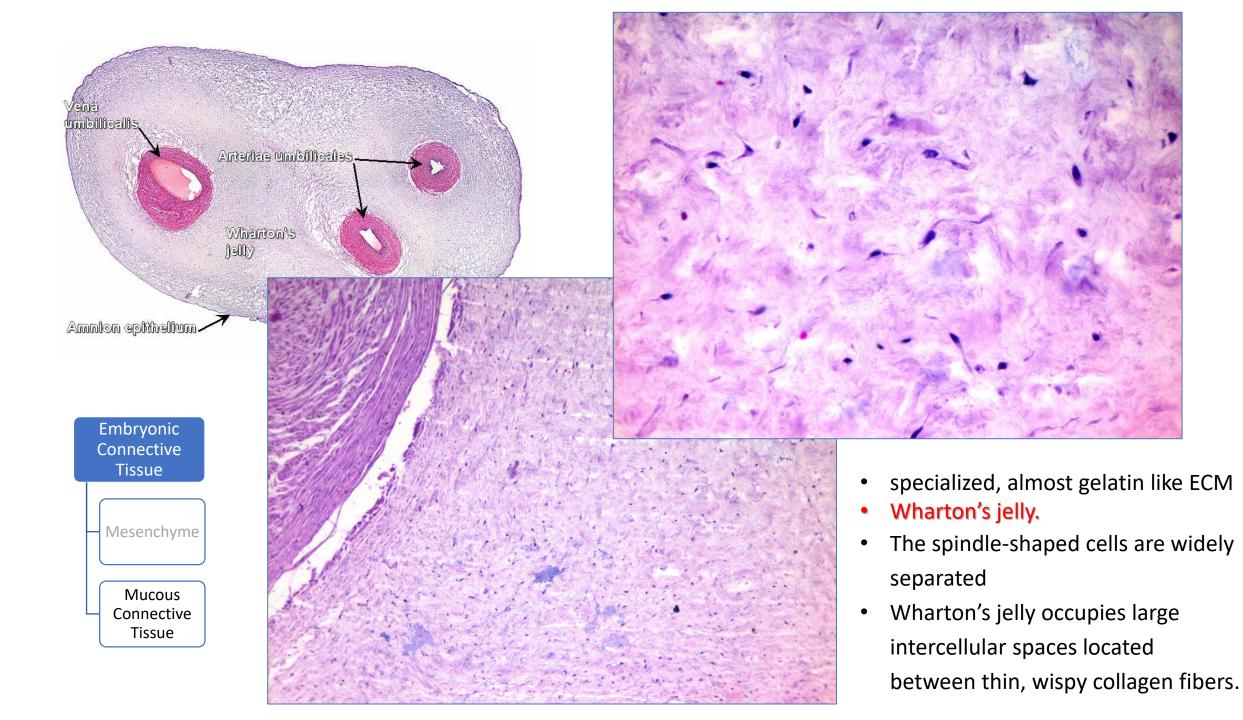

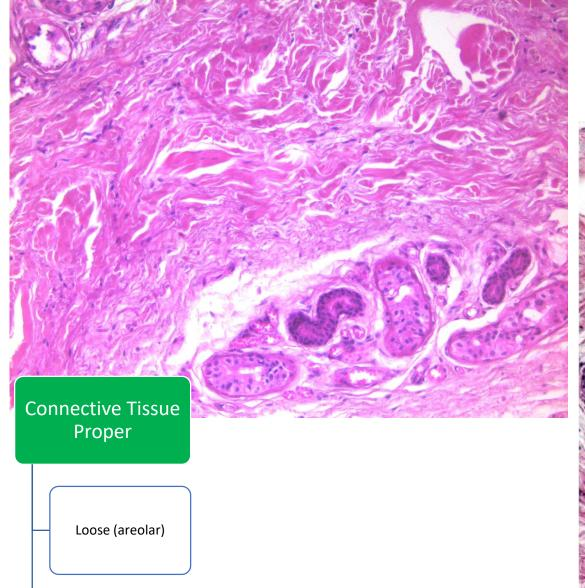

Rich in ground substance and cells, relatively poor in fibrils

Loose connective tissue

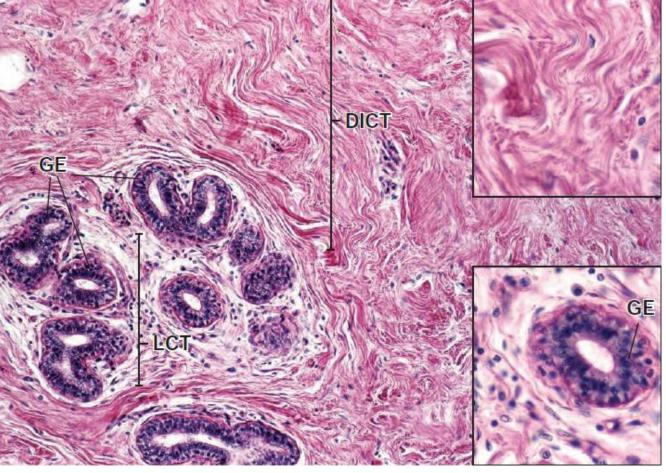

Dense connective tissue

•Irregular •Regular Mostly collagen bundles, extends in different directions Cells are scattered and generally uniform = fibroblast Small amount of ground substance

Dense irregular connective tissue

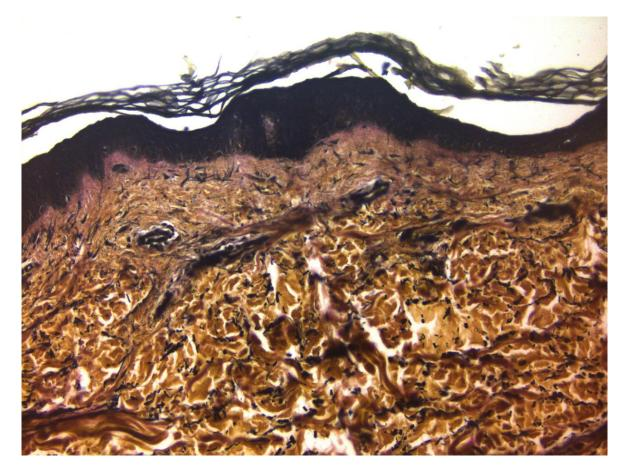

Skin Verhoeff

Colon H&E

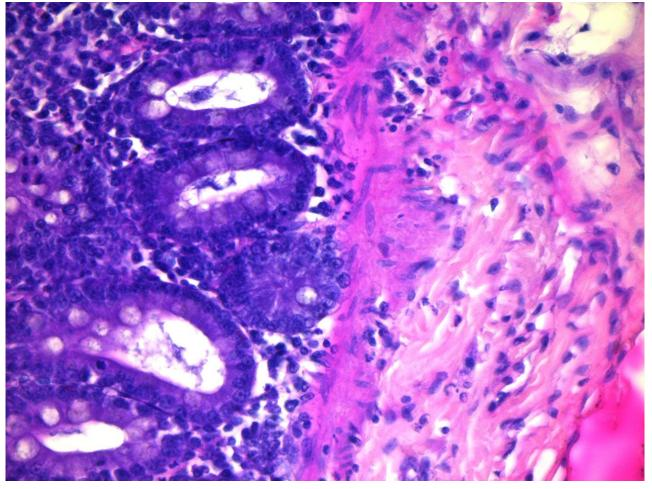

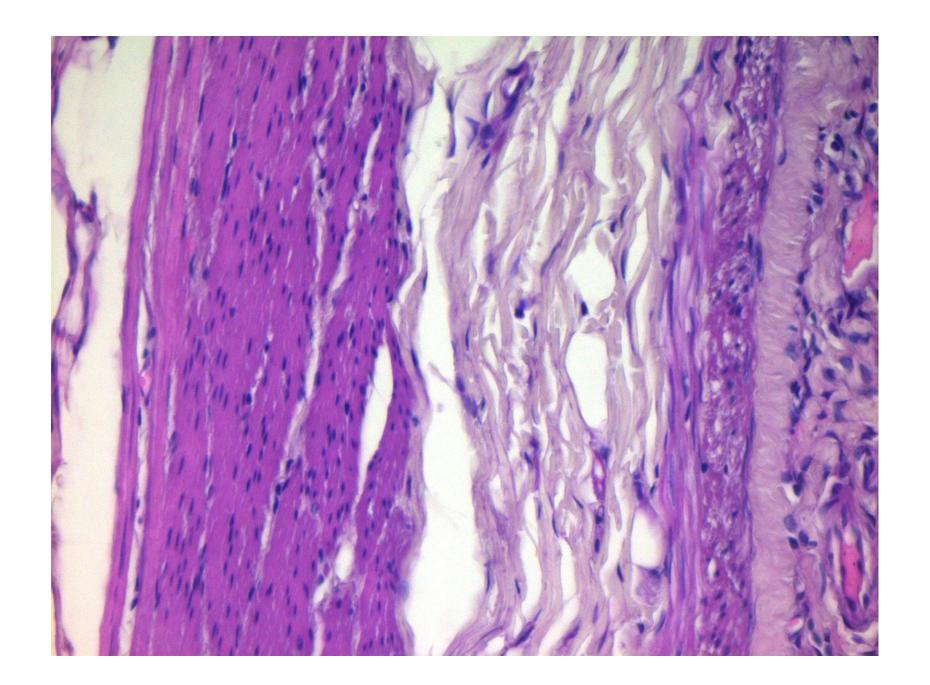



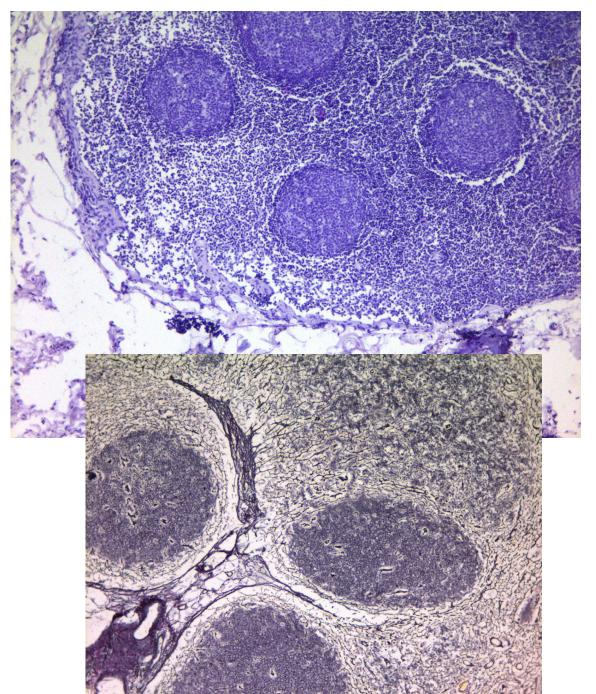

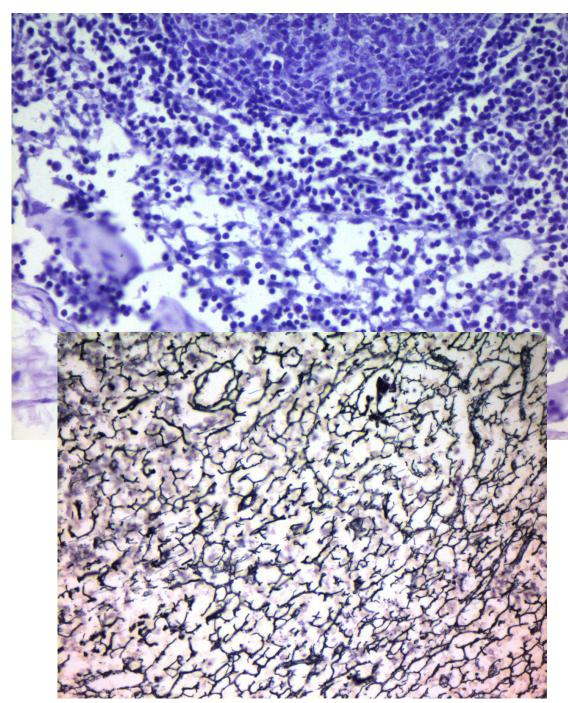

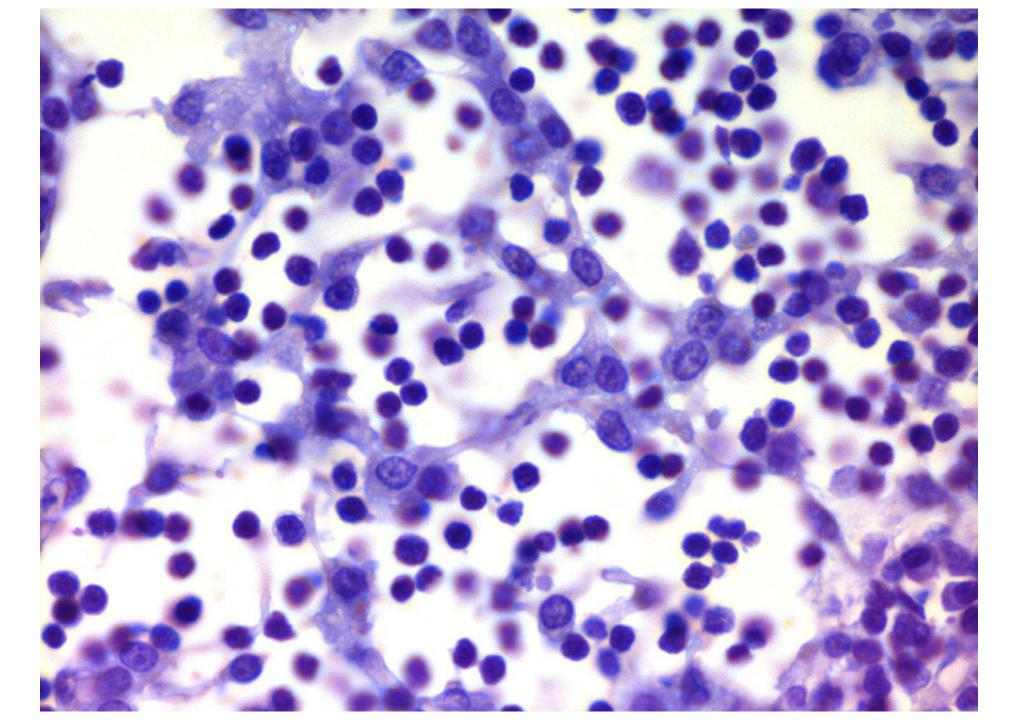

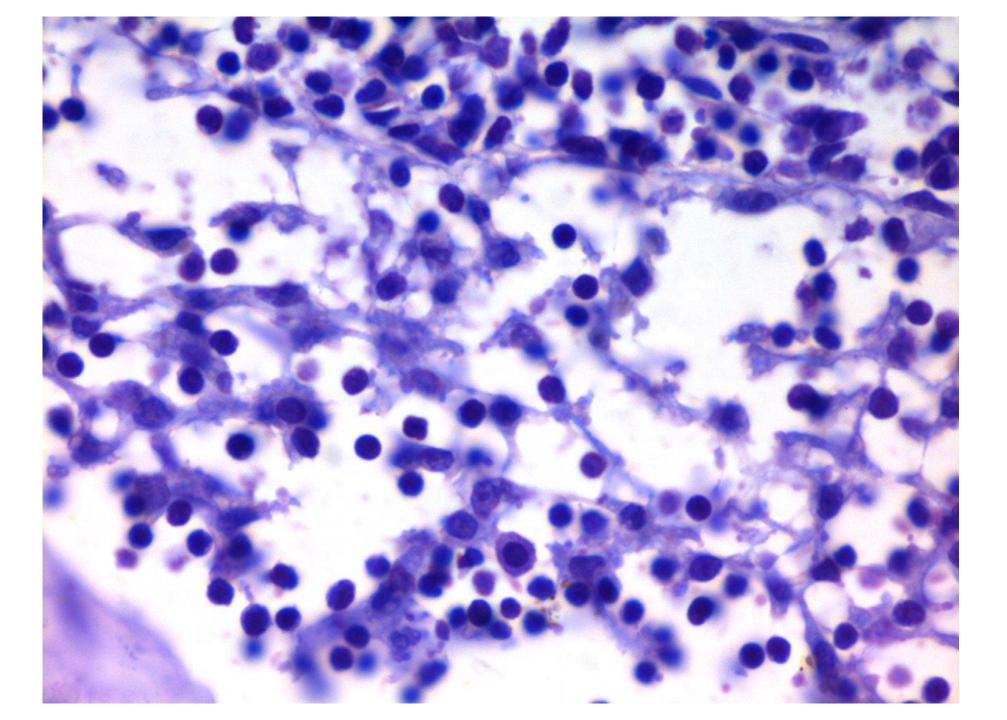

Connective Tissue Cells

Resident cells in connective tissue

- **Fibroblasts** and related cells **myofibroblasts**,
- Macrophages,
- Adipocytes,
- Mast cells, and
- Adult stem cells

<u>Transient cells in connective</u> <u>tissue</u>

- Lymphocytes,
- Plasma cells,
- Neutrophils,
- Eosinophils,
- Basophils,
- Monocytes.

migrated into the tissue from the blood in response to specific stimuli

Cells of Connective Tissue

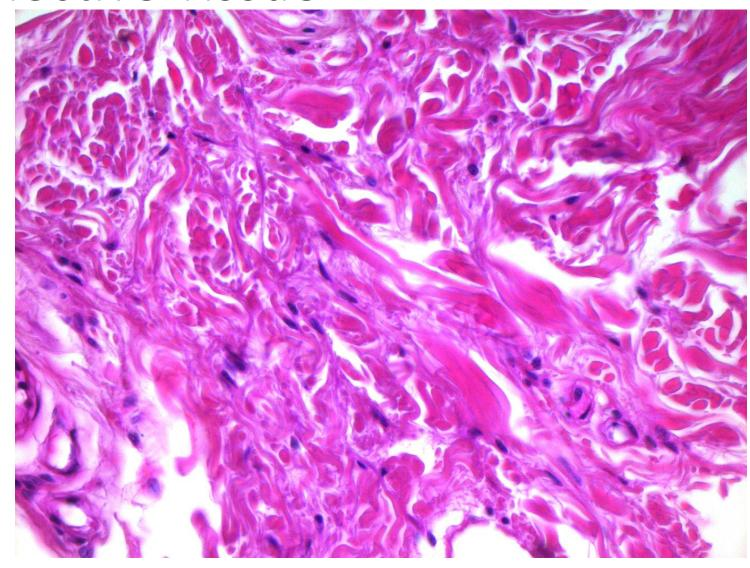

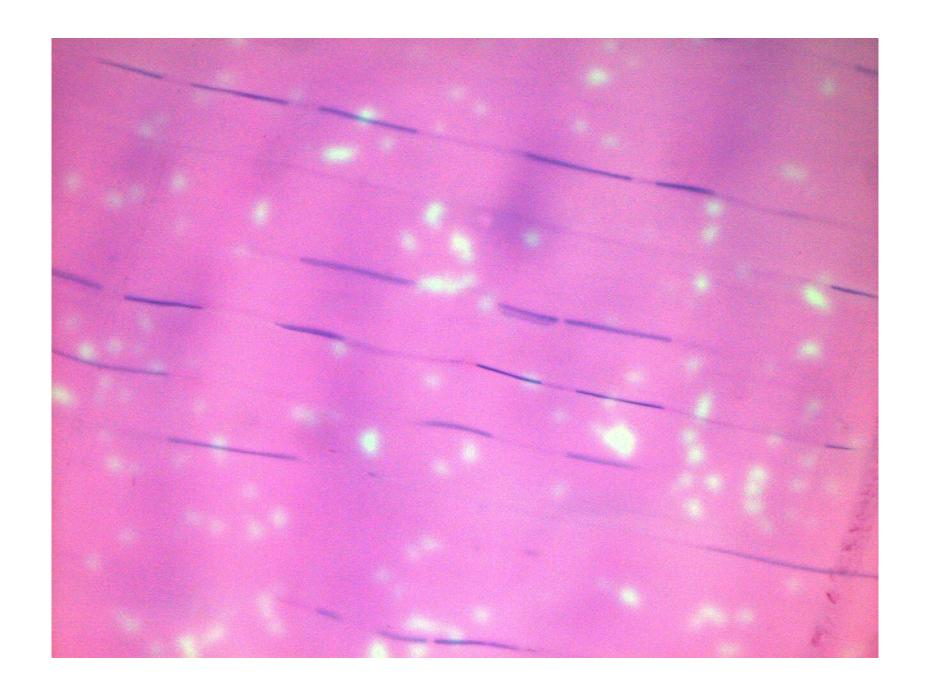

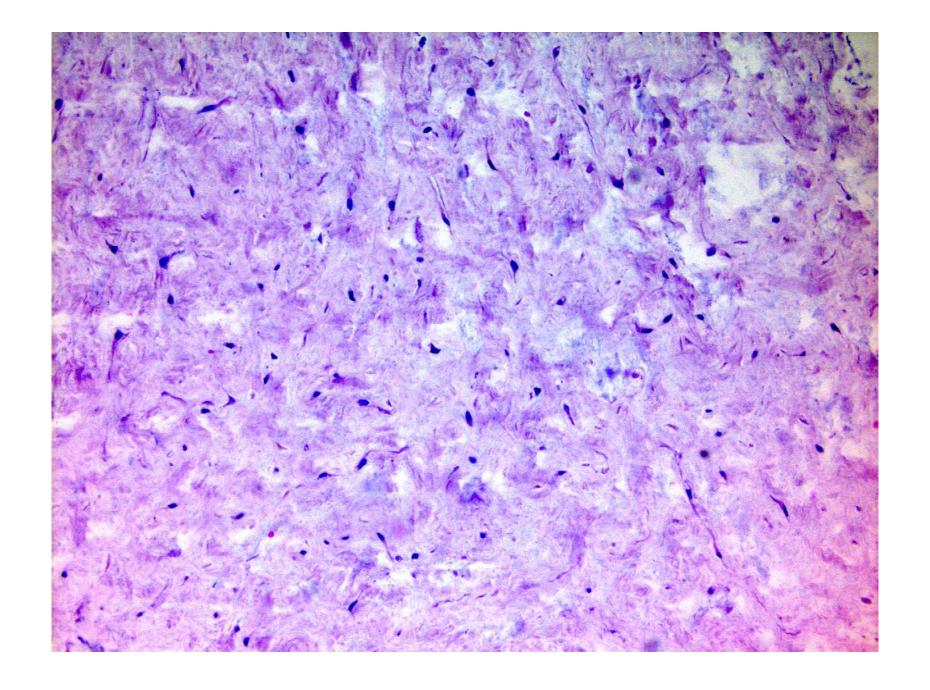

Cells and Fibers of Connective Tissue

1. Cells of Connective Tissue - Fibroblast, Histiocyte

Stain: Hematoxylin-Eosin

Organ/Tissue: Fundus Region of Stomach

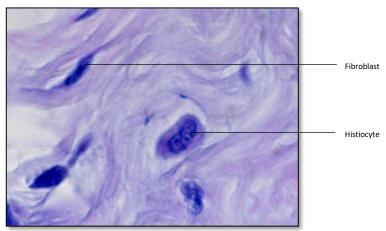

2. Cells of Connective Tissue - Mastocyte

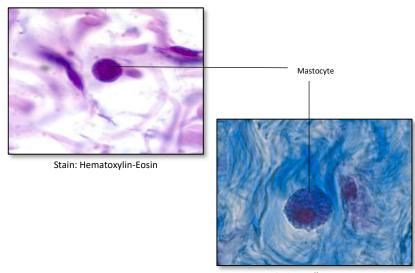

Stain: Mallory Azan

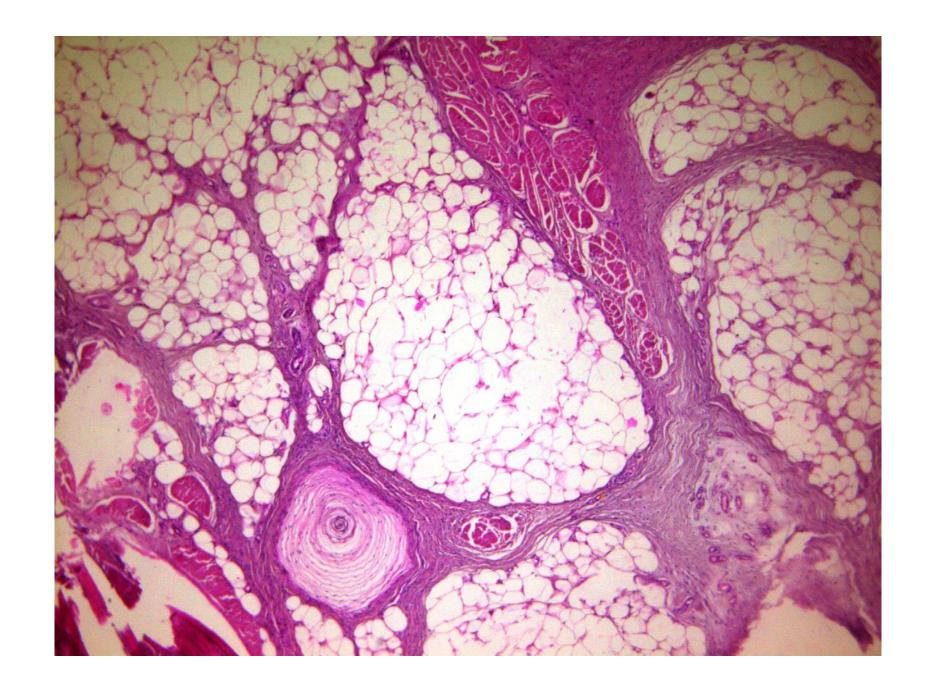

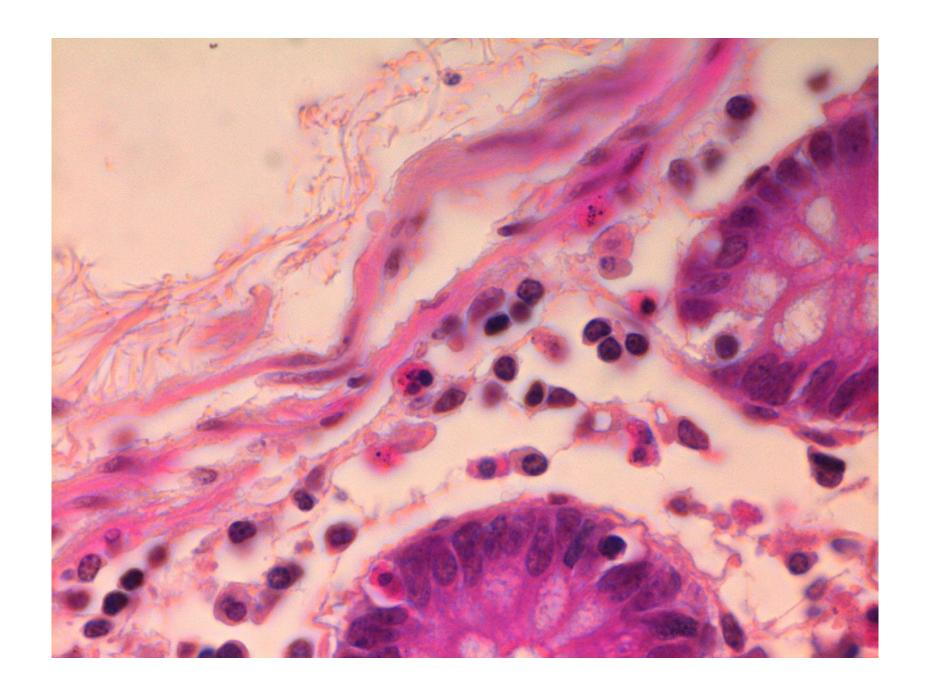

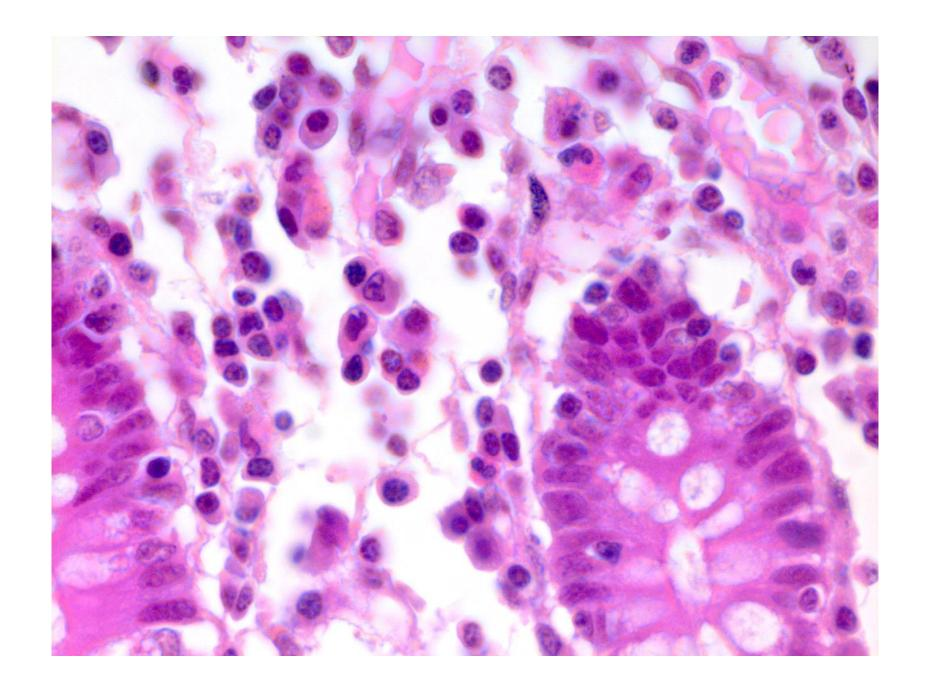

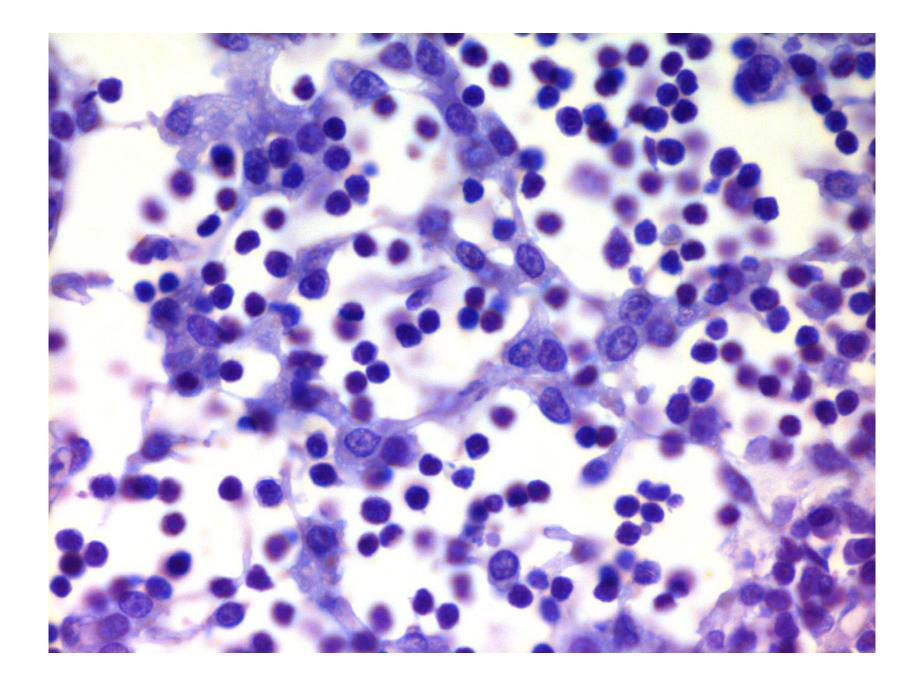

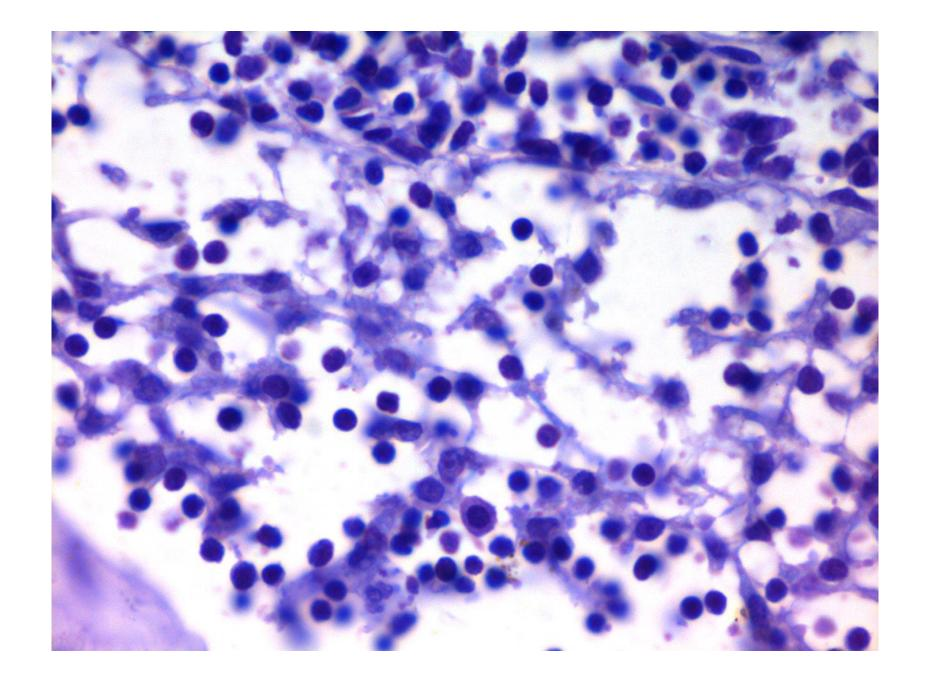

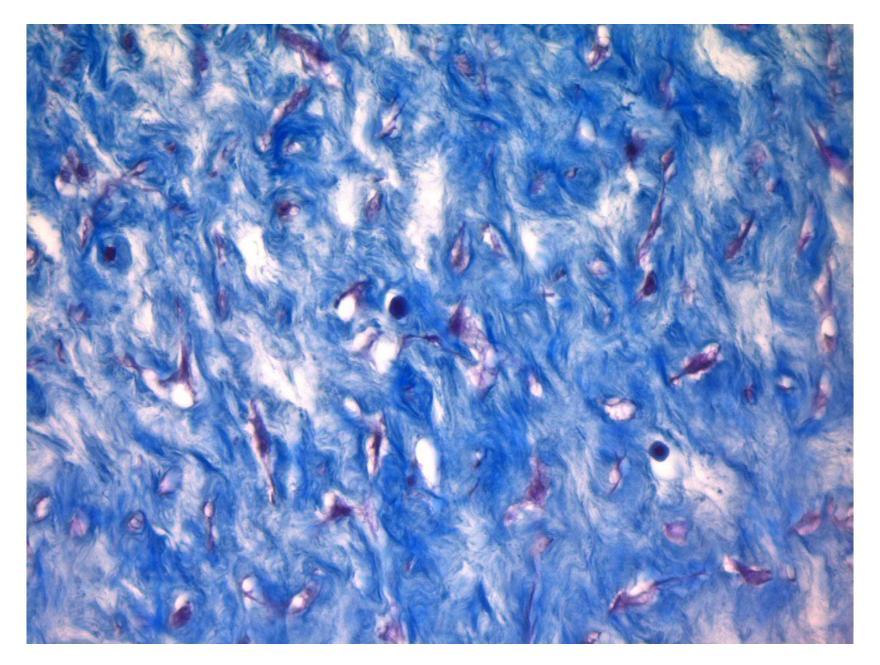

Umbilical cord Mallory Aorta Orcein

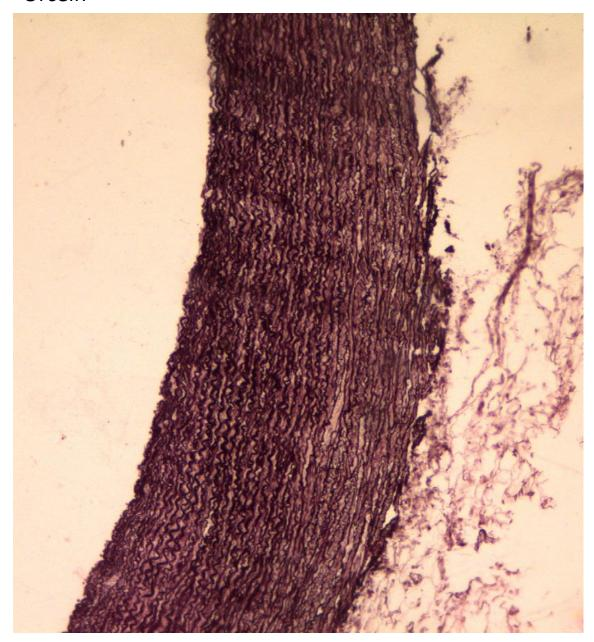



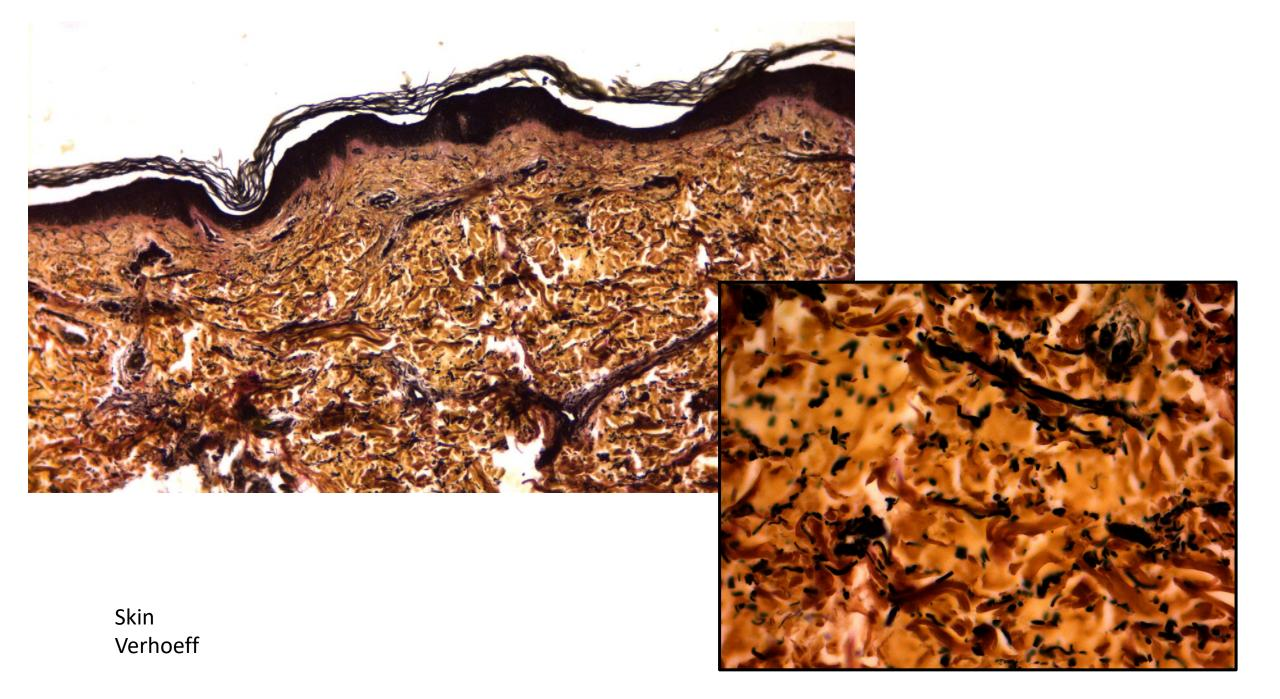

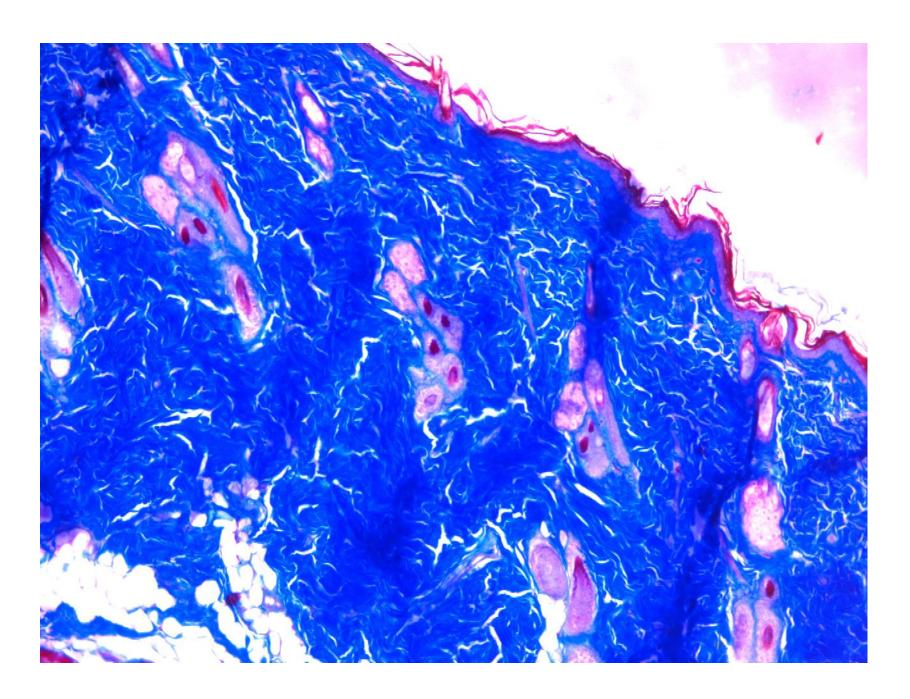

Skin Mallory

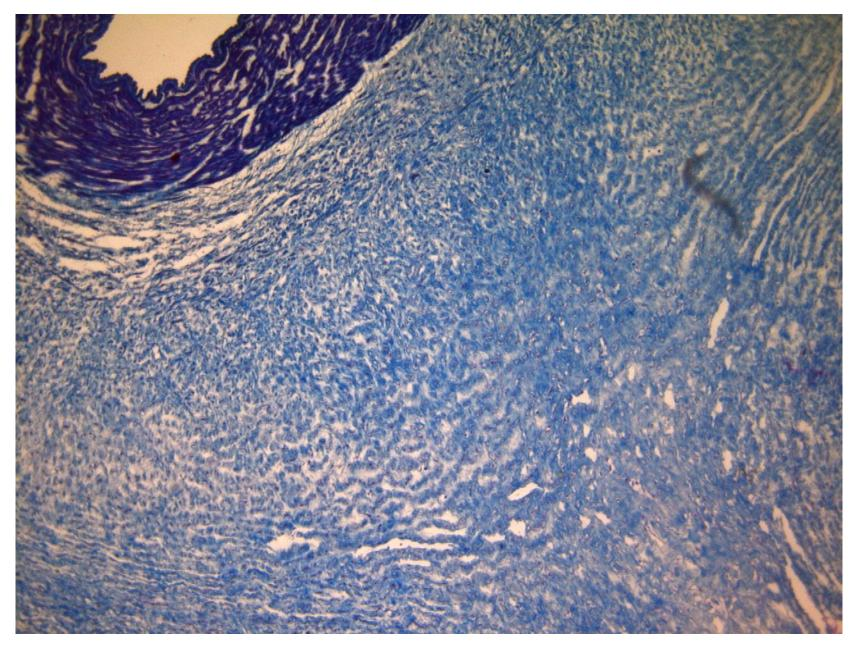

Umbilical cord Mallory

