Anatomi ve Fizyoloji

Üst ekstremité kasları
6.hft

Serap Alsancak

- M. Deltoideus
- M. Triceps brachii

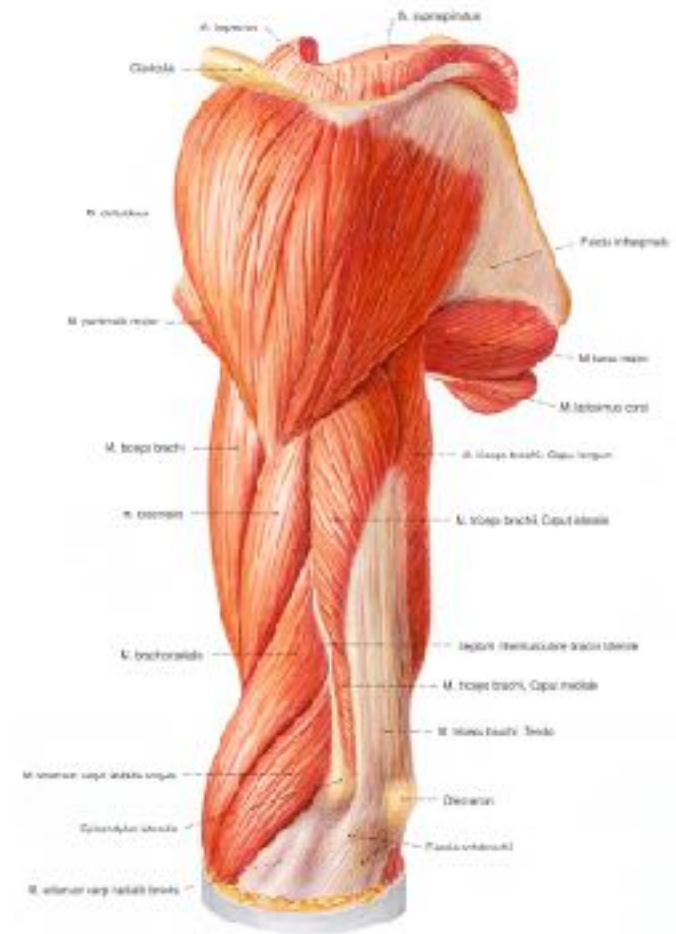

- M. Bicepsbrachi
- M. Brachialis



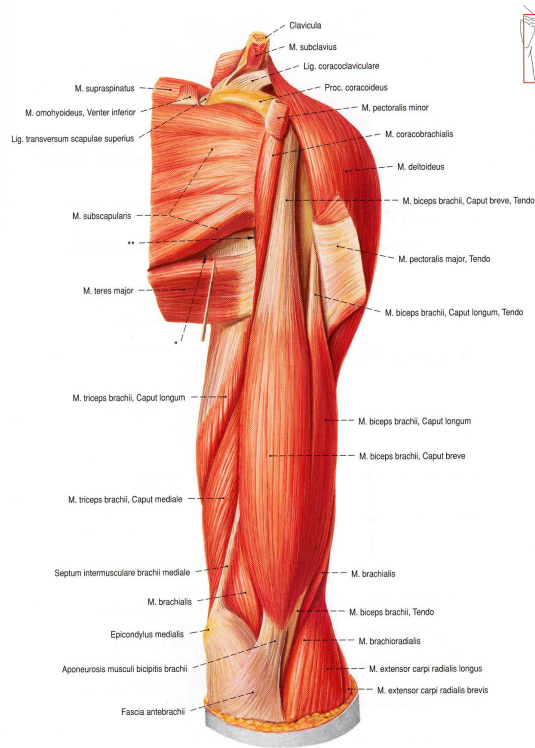

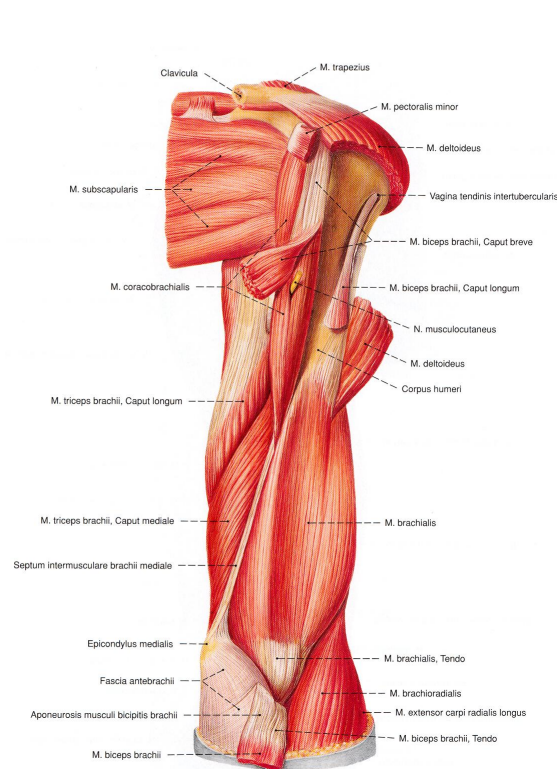

Önkolun Flexor Kompartman Kasları

- M. Palmaris Longus
- M. Flexor Carpi Radialis
- M. Flexor Digitorum Superficialis
- M. Flexor Carpi Ulnaris
- M. Flexor Digitorum Profundus



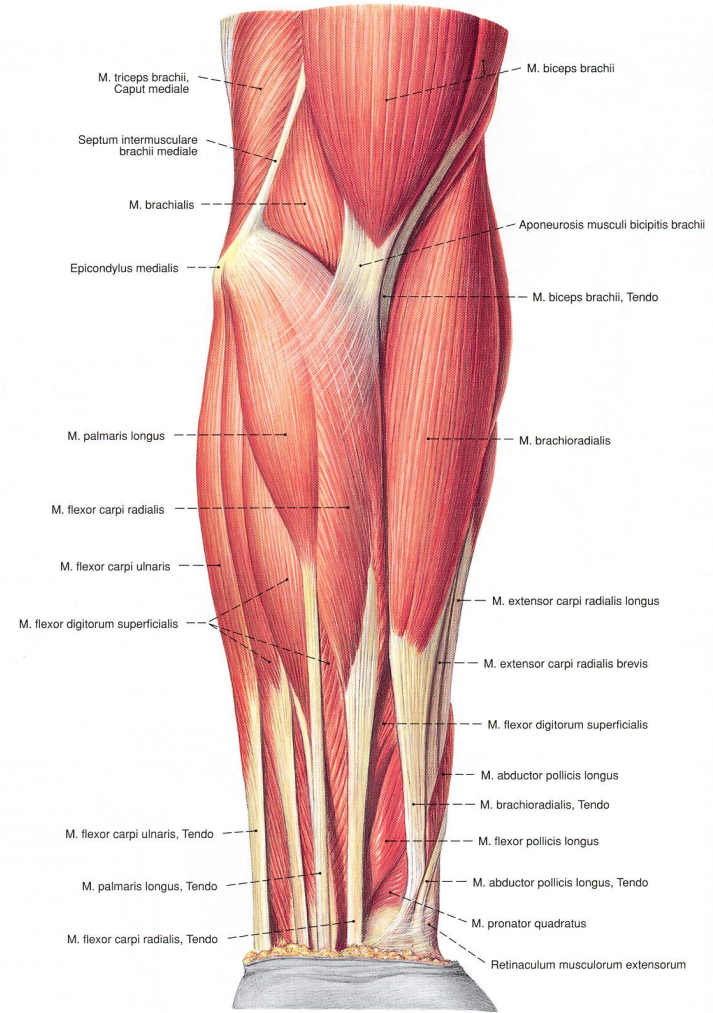

Önkol extansör kasları

- M. Brachioradialis
- M. Extansör carpi radialis longus/brevis
- M. Extansör digitorum
- M. Extansör carpi ulnaris
- M. Abductor pollicis longus
- M. Extansör pollicis Longus/brevis
- M. Extansör digiti minimi

