

Anatomi ve Fizyoloji

Columna vertebralis ve gövde kasları
7.hft

Serap Alsancak

Gövde ön yüz kasları

- M. Pectoralis
- M. Abdominus (Rectus abdominus/Transversus abdominus/Obligus abdominus internus ve externus)
- M. Serratus Anterior



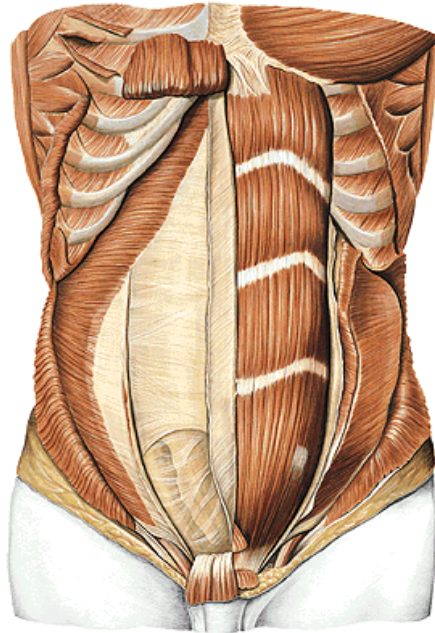

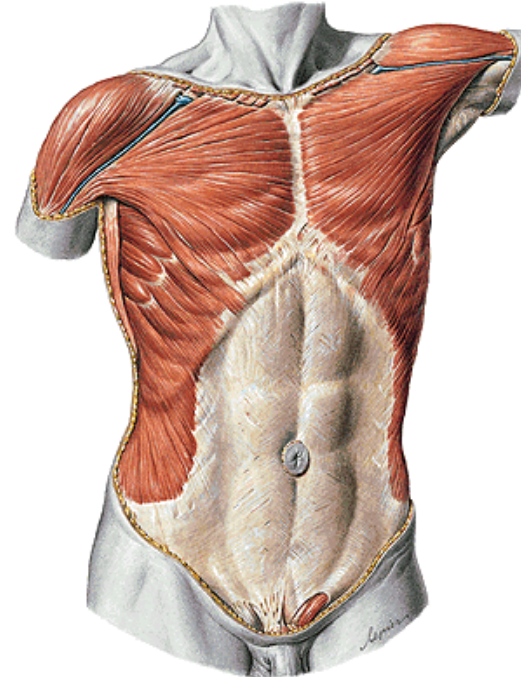

Gövde ön yüz kasları

- M. Trapezius
- M. Latissimus dorsi

