ORBITA





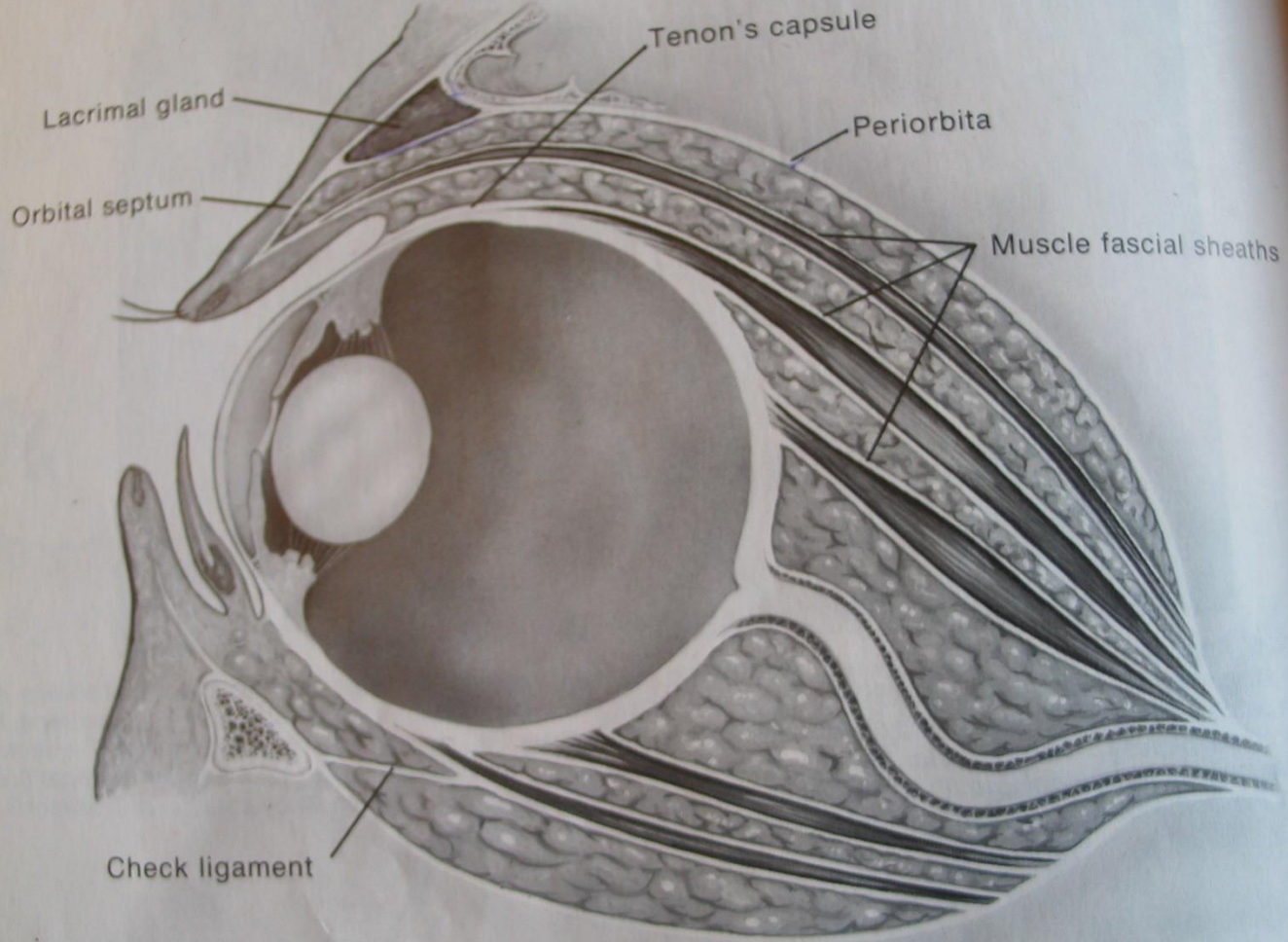

RETROBULBER APSE-ORBİTAL SELÜLİTİS

- ▶ Kemozis
- ▶ Ağız hareketlerinde ağrı
- ▶ Üst son molar diş arkasında fluktuan kırmızı şişkinlik
- ▶ 3. göz kapağı protrüzyonu
- ▶ Ekzoftalmus
- ▶ Periorbital şişkinlik
- ▶ Anoreksi



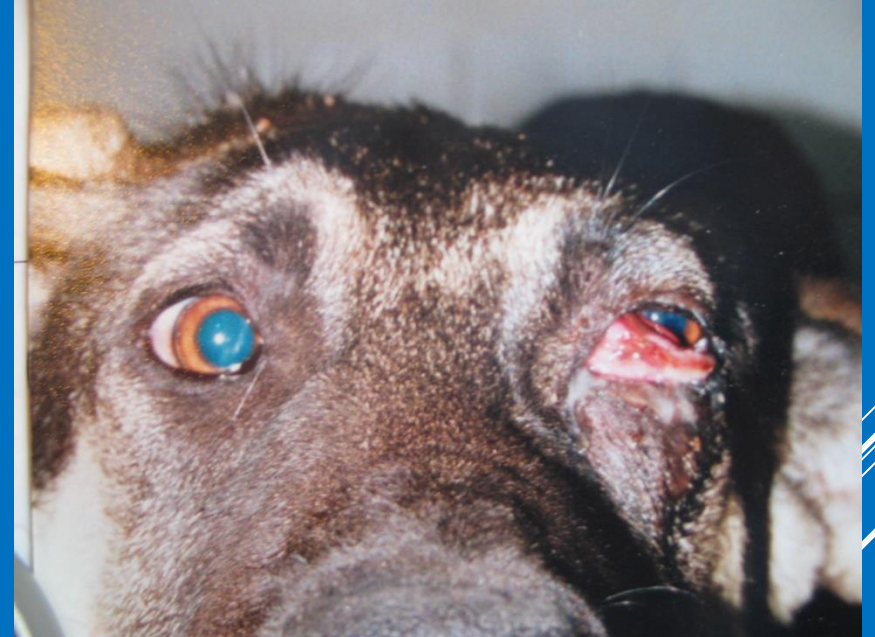

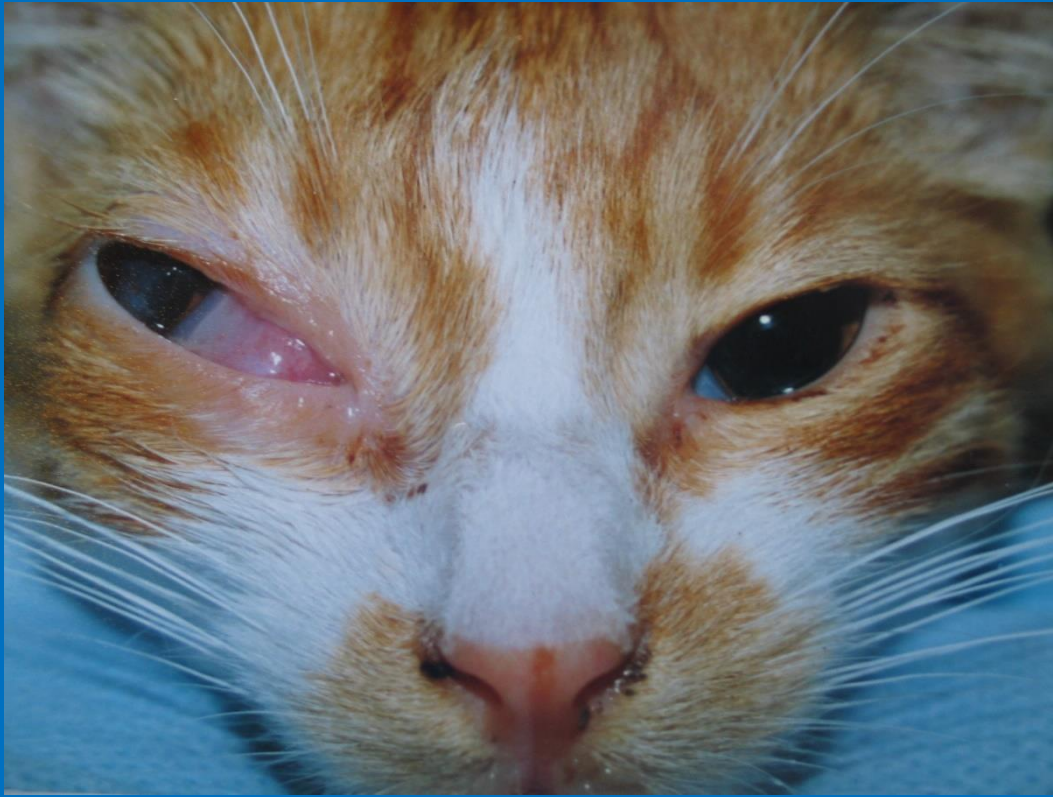

RETROBULBER APSE-ORBİTAL
SELÜLİTİS





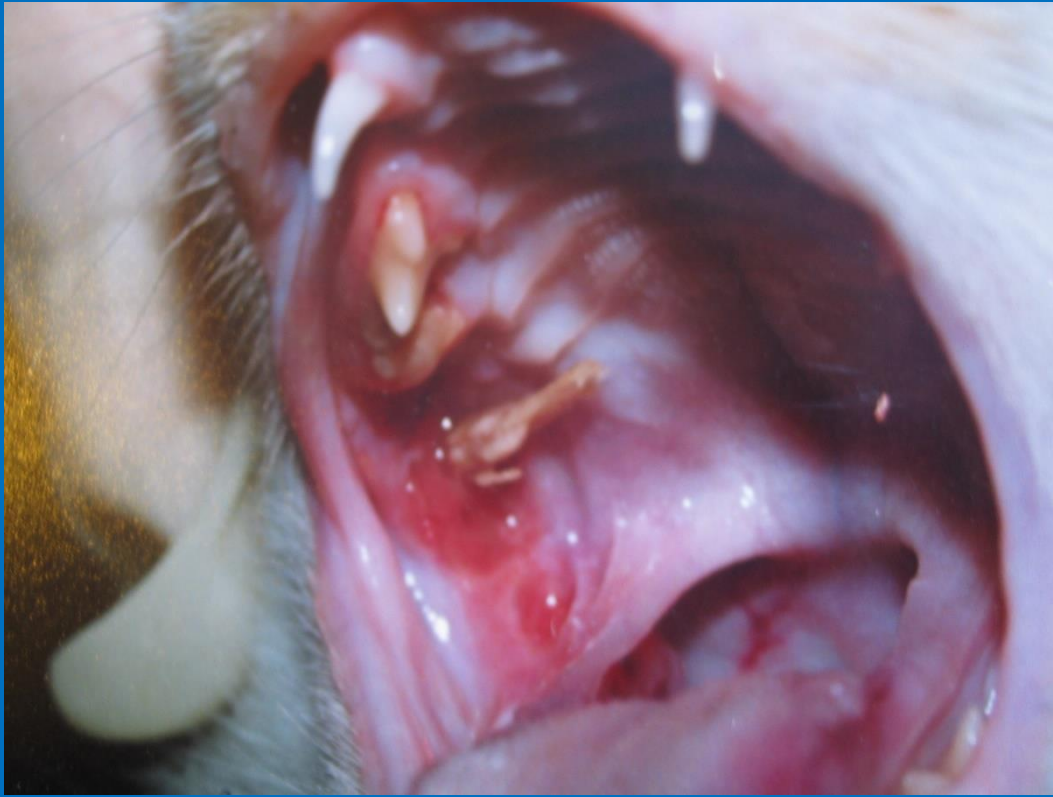

RETROBULBER APSE-ORBİTAL
SELÜLİTİS



PROPTOZIS

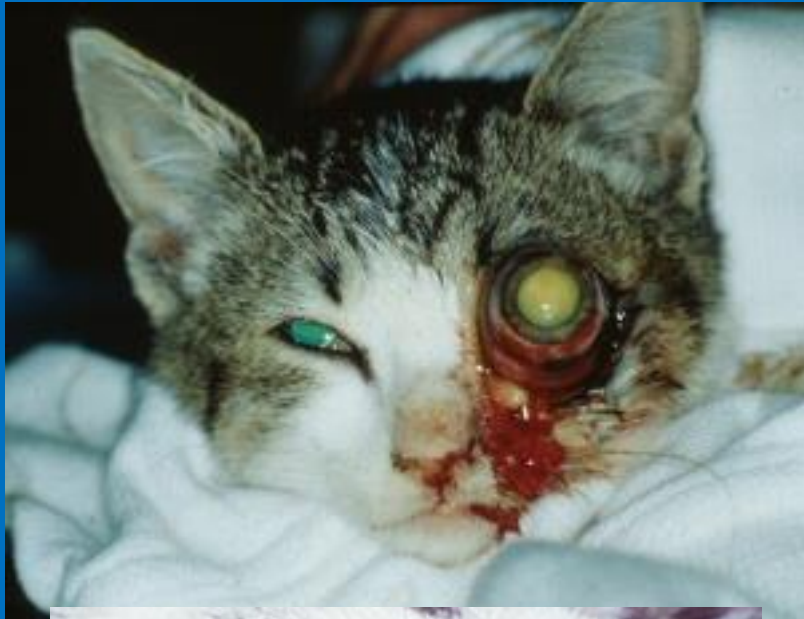

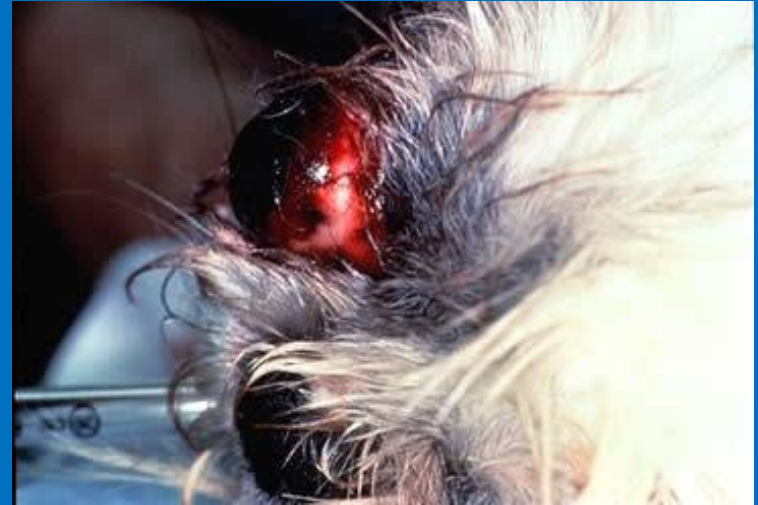

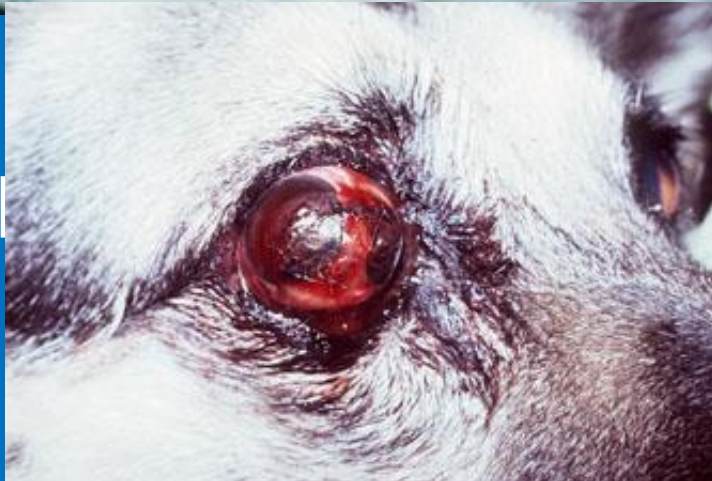

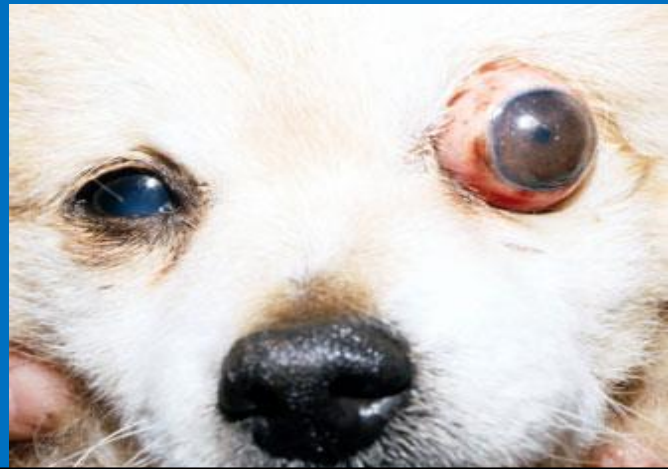

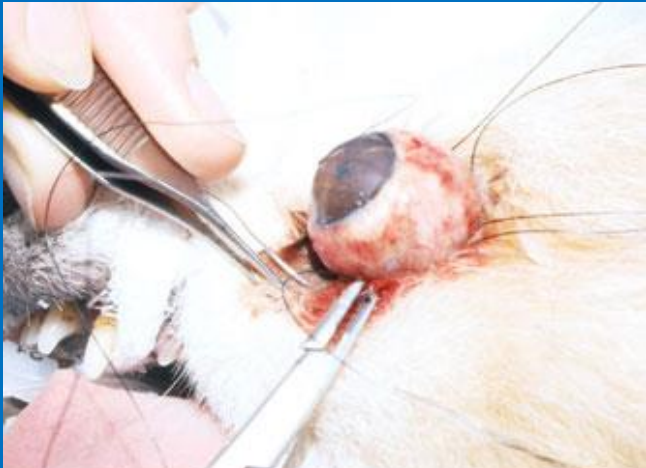

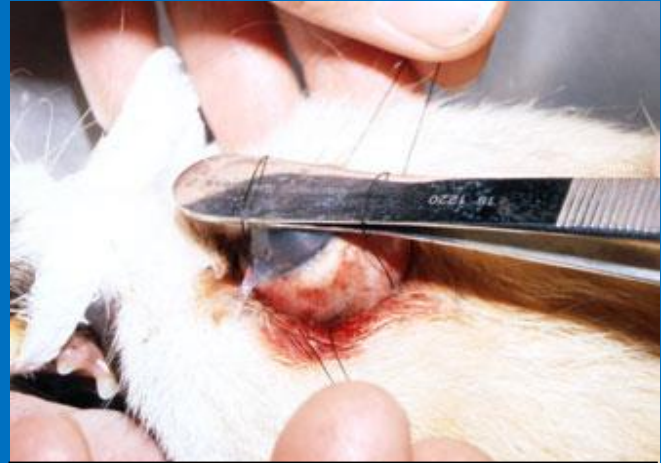

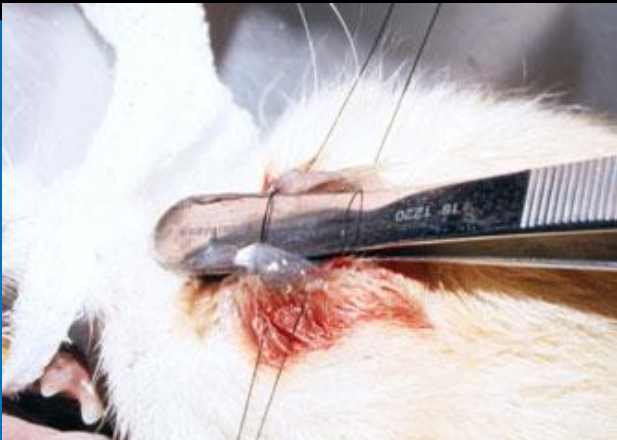

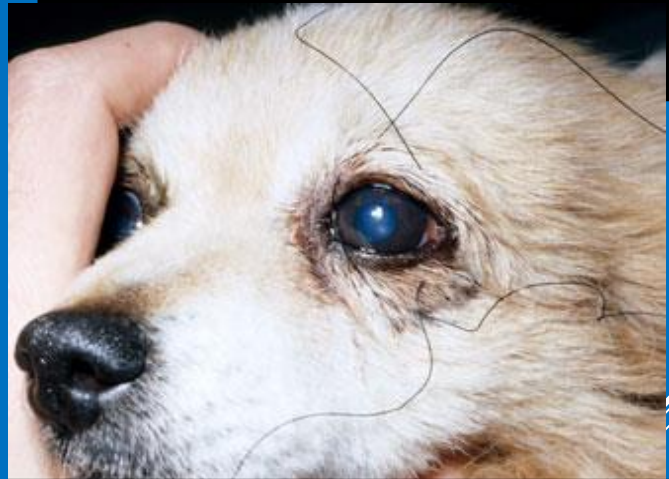

ENÜ

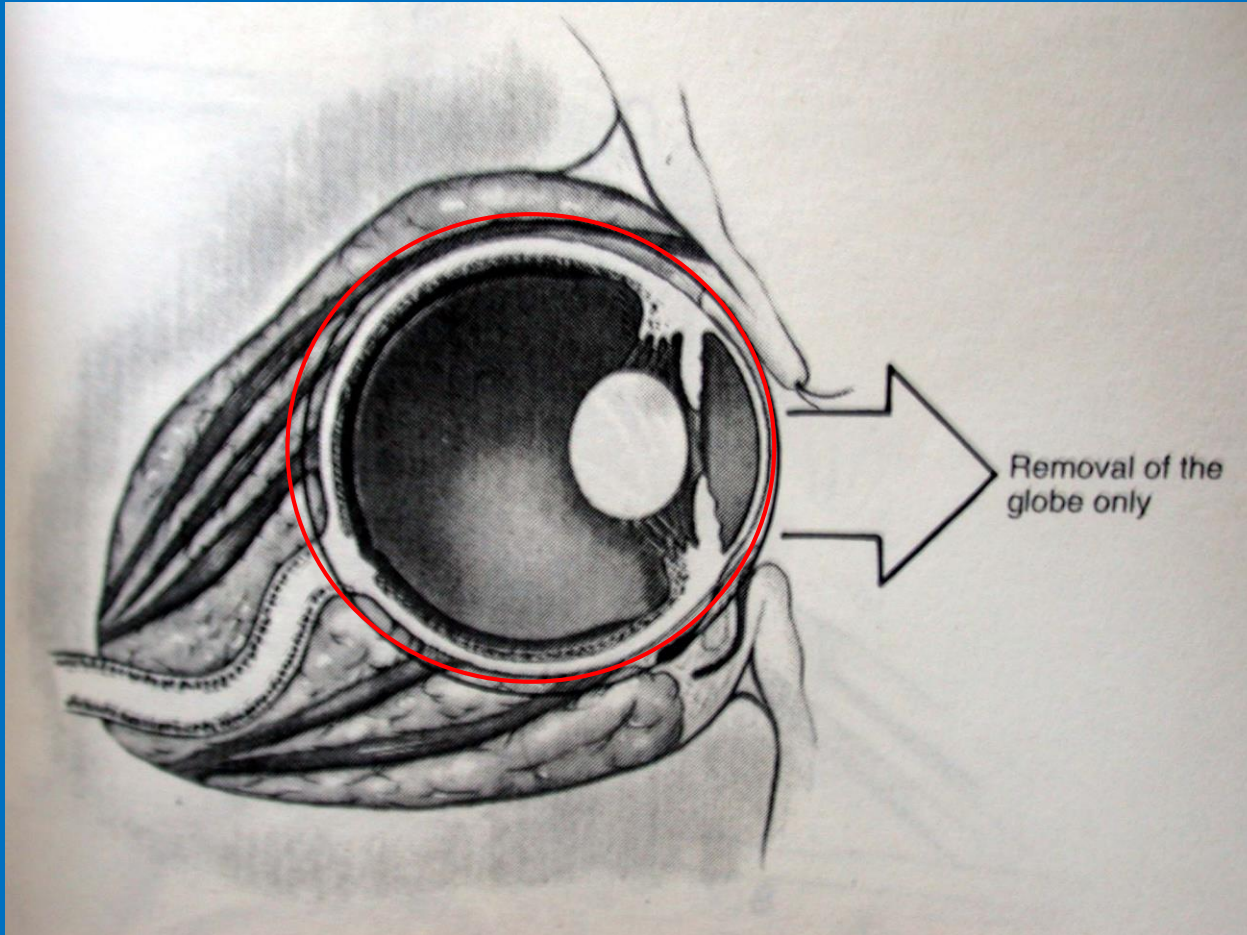

ENÜKLEASYO BULBİ

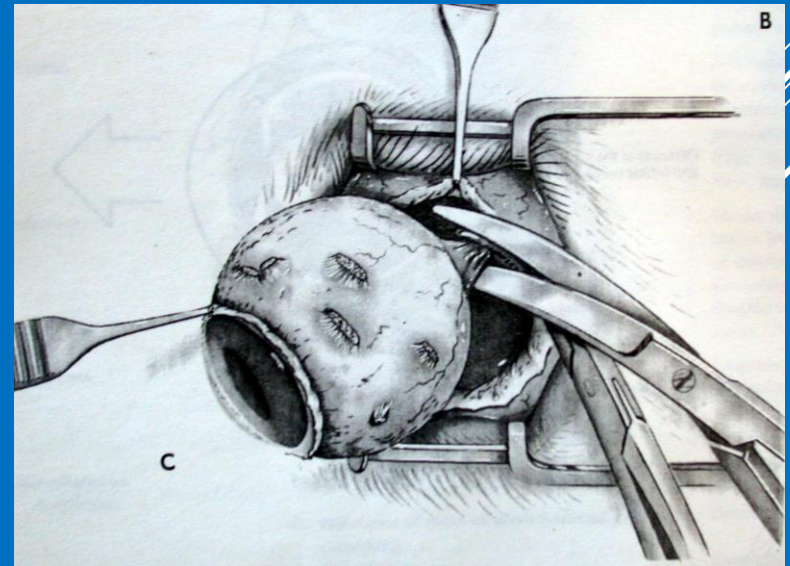

EVISER



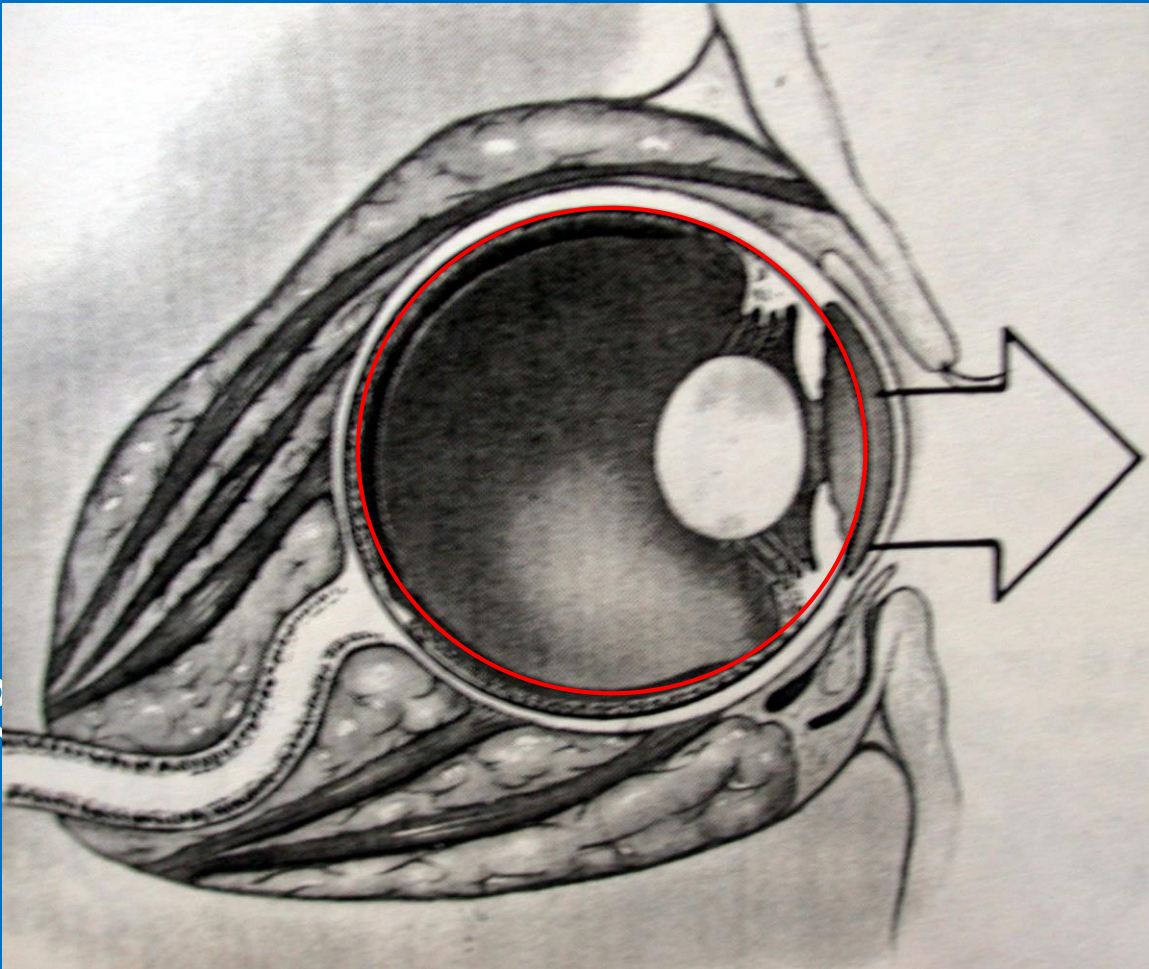

EKZANTE





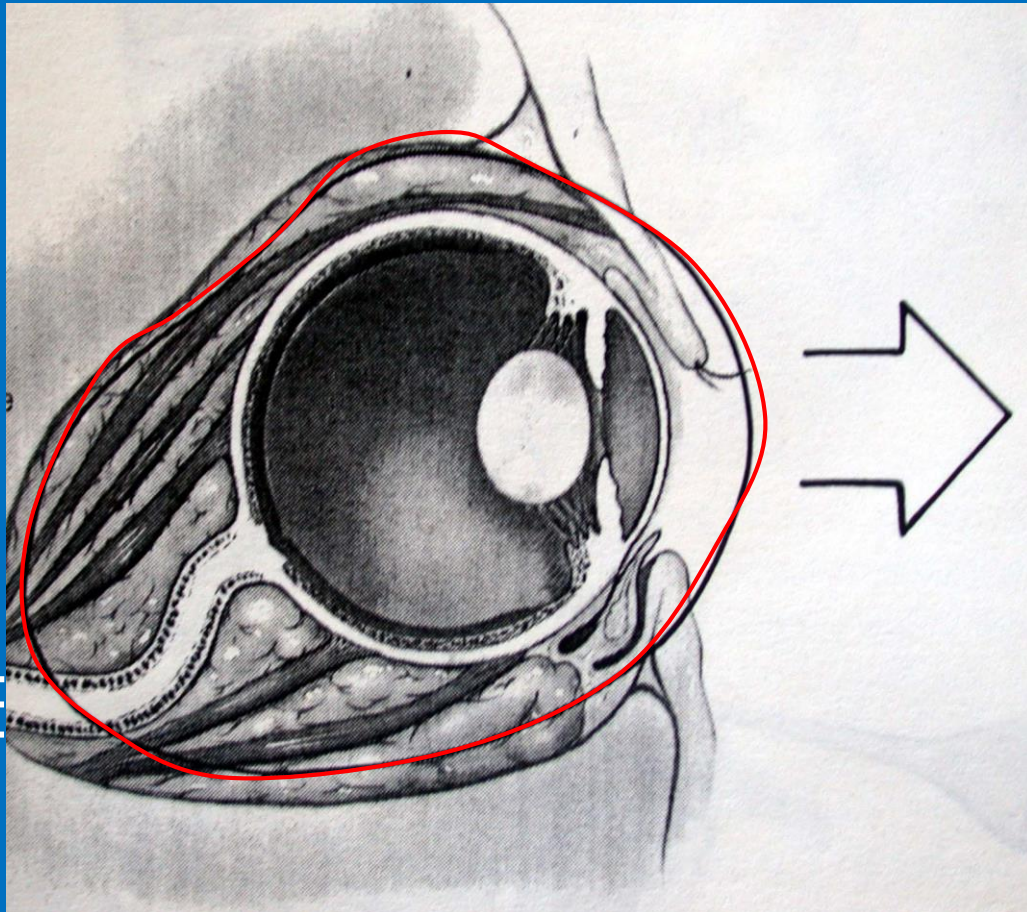

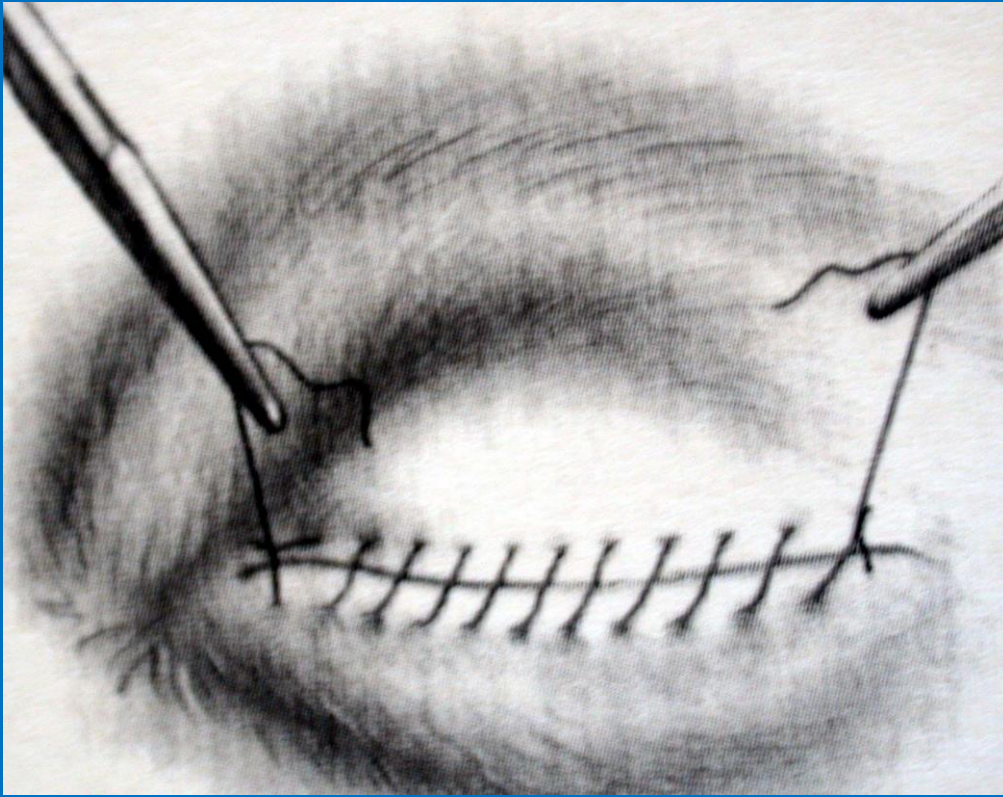

TRANSPALPEBRAL ENÜKLEASYON

