- Articulatio sternoclavicularis
- Articulatio acromioclavicularis



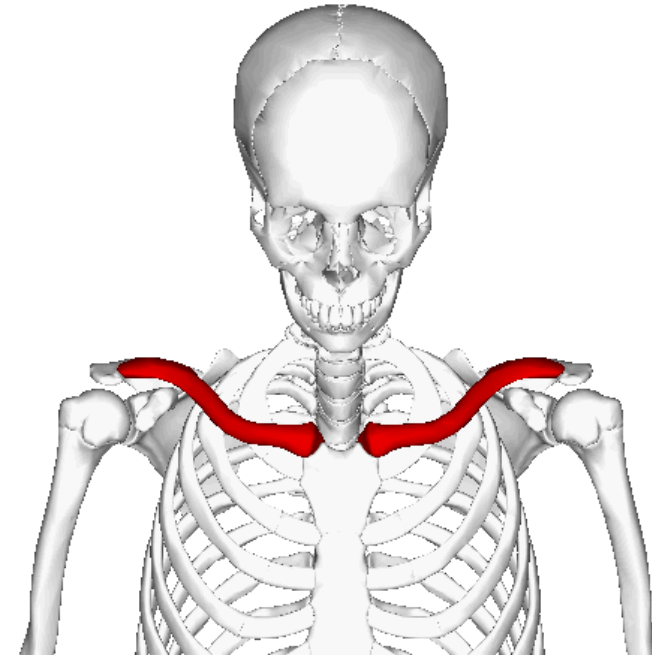

- Articulatio Humeri



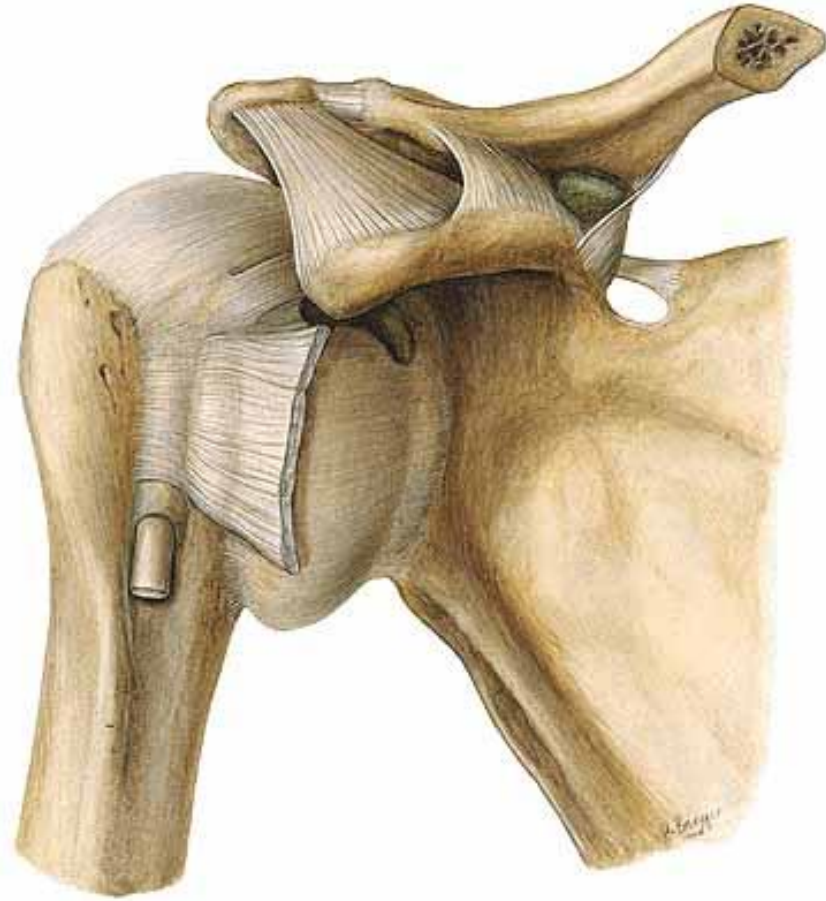

- **Articulatio Cubiti**
 - Articulatio Humeroulnaris
 - Articulatio Humeroradialis
 - Articulatio Radioulnaris Proximalis
- **Articulatio Radioulnaris Distalis**

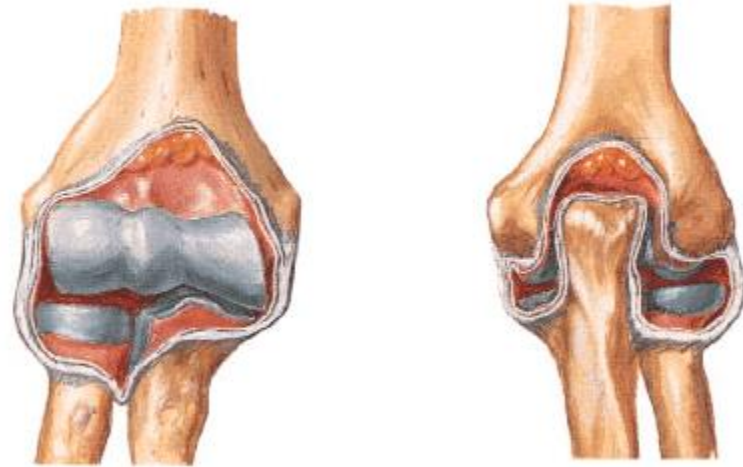

- Articulatio Radiocarpalis



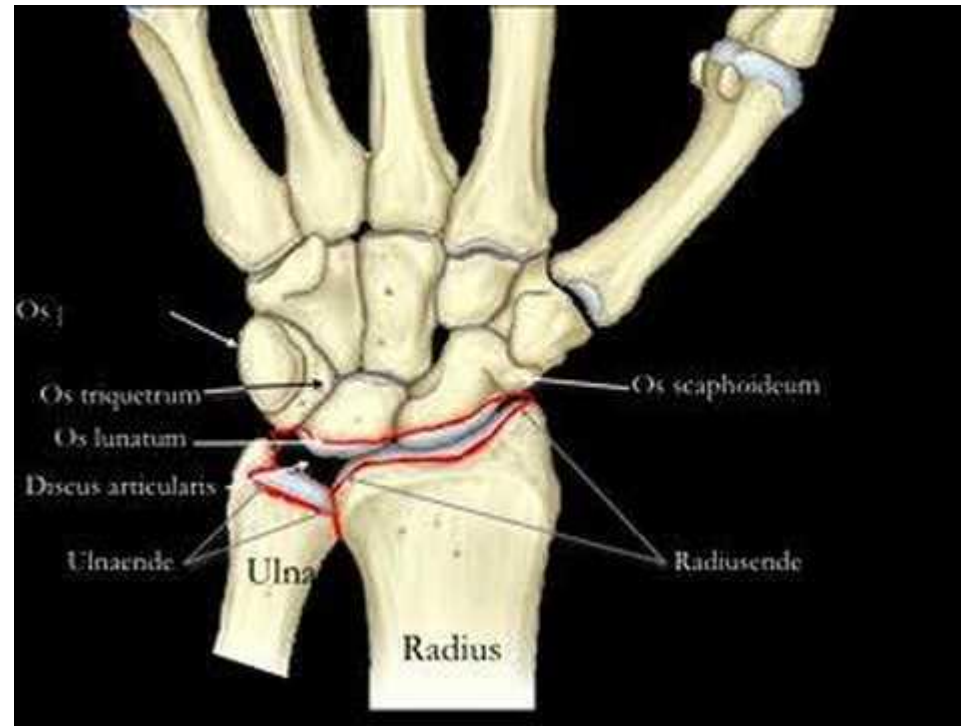

- **Articulationes Manus**
 - Articulationes Intercarpales
 - Articulatio Mediocarpalis
 - Articulatio Carpometacarpalis Pollicis
 - Articulationes Carpometacarpales 2-3-4-5
 - Articulationes Intermetacarpales
 - Articulationes Metacarpophalangeales
 - Articulationes Interphalangeales

- Articulatio Genus
 - Femur-Tibia-Patella



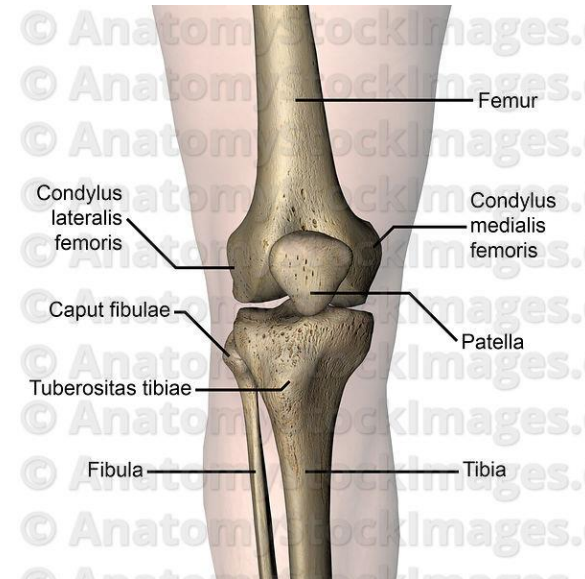

- Articulatio tibiofibularis proximalis
- Articulatio tibiofibularis distalis

- Articulatio talocruralis
 - Tibia-Fibula-Talus
- Articulatio subtalaris(talocalcanea)
 - Talus-calcaneus